

Prostate Cancer: Research to Improve Screening, Diagnosis, Staging and Treatment

Peter A. Pinto, M.D.



Tenure Track Investigator
Head, Prostate Cancer Section
Urologic Oncology Branch
Center for Cancer Research
National Cancer Institute
National Institutes of Health





May 6, 2014



Estimated New Cases*

			Males	Females			
Prostate	217,730	28%			Breast	207,090	28%
Lung & bronchus	116,750	15%			Lung & bronchus	105,770	14%
Colon & rectum	72,090	9%			Colon & rectum	70,480	10%
Urinary bladder	52,760	7%			Uterine corpus	43,470	6%
Melanoma of the skin	38,870	5%			Thyroid	33,930	5%
Non-Hodgkin lymphoma	35,380	4%			Non-Hodgkin lymphoma	30,160	4%
Kidney & renal pelvis	35,370	4%			Melanoma of the skin	29,260	4%
Oral cavity & pharynx	25,420	3%			Kidney & renal pelvis	22,870	3%
Leukemia	24,690	3%			Ovary	21,880	3%
Pancreas	21,370	3%			Pancreas	21,770	3%
All Sites	789,620	100%			All Sites	739,940	100%

Estimated Deaths

			Males	Females			
Lung & bronchus	86,220	29%			Lung & bronchus	71,080	26%
Prostate	32,050	11%			Breast	39,840	15%
Colon & rectum	26,580	9%			Colon & rectum	24,790	9%
Pancreas	18,770	6%			Pancreas	18,030	7%
Liver & intrahepatic bile duct	12,720	4%			Ovary	13,850	5%
Leukemia	12,660	4%			Non-Hodgkin lymphoma	9,500	4%
Esophagus	11,650	4%			Leukemia	9,180	3%
Non-Hodgkin lymphoma	10,710	4%			Uterine Corpus	7,950	3%
Urinary bladder	10,410	3%			Liver & intrahepatic bile duct	6,190	2%
Kidney & renal pelvis	8,210	3%			Brain & other nervous system	5,720	2%
All Sites	299,200	100%			All Sites	270,290	100%

PCa Screening

“Prostate cancer is a serious health problem that affects thousands of men and their families. But before getting a PSA test, all men deserve to know what the science tells us about PSA screening: there is a very small potential benefit and significant potential harms. We encourage clinicians to consider this evidence and not screen their patients with a PSA test unless the individual being screened understands what is known about PSA screening and makes the personal decision that even a small possibility of benefit outweighs the known risk of harms.” Grade D recommendation

*USPSTF Co-Chair Michael LeFevre, M.D., M.S.P.H.
May 22, 2012*

The NEW ENGLAND JOURNAL *of* MEDICINE

ESTABLISHED IN 1812

JULY 19, 2012

VOL. 367 NO. 3

Radical Prostatectomy versus Observation for Localized Prostate Cancer

Timothy J. Wilt, M.D., M.P.H., Michael K. Brawer, M.D., Karen M. Jones, M.S., Michael J. Barry, M.D., William J. Aronson, M.D., Steven Fox, M.D., M.P.H., Jeffrey R. Gingrich, M.D., John T. Wei, M.D., Patricia Gilhooly, M.D., B. Mayer Grob, M.D., Imad Nsouli, M.D., Padmini Iyer, M.D., Ruben Cartagena, M.D., Glenn Snider, M.D., Claus Roehrborn, M.D., Ph.D., Roohollah Sharifi, M.D., William Blank, M.D., Parikshit Pandya, M.D., Gerald L. Andriole, M.D., Daniel Culkin, M.D., and Thomas Wheeler, M.D.,
for the Prostate Cancer Intervention versus Observation Trial (PIVOT) Study Group

Compared to observation, prostatectomy did not significantly improve overall or cancer specific survival over a 12 yr period (PSA era) in localized low risk prostate cancer



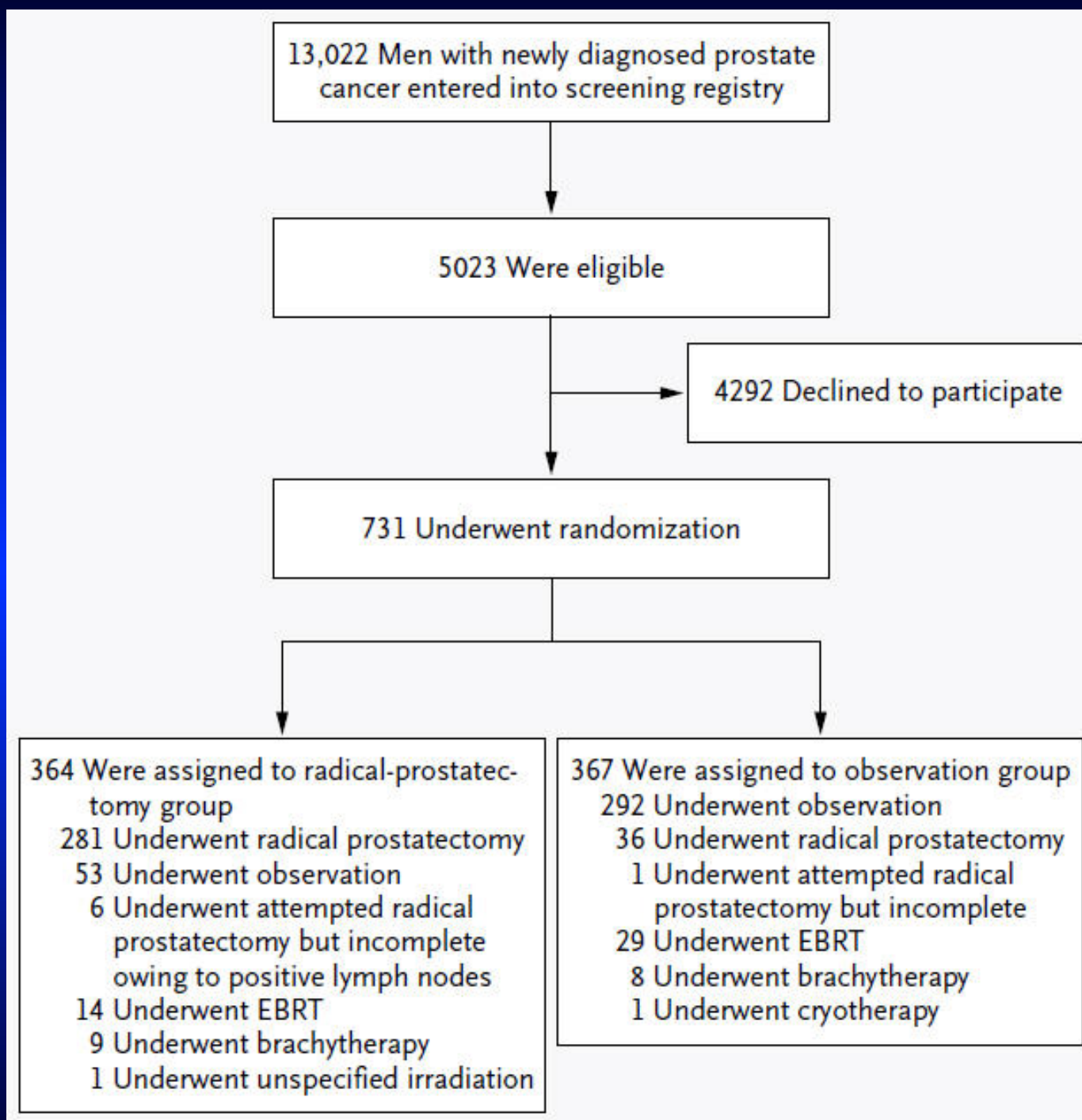

A Death from Any Cause



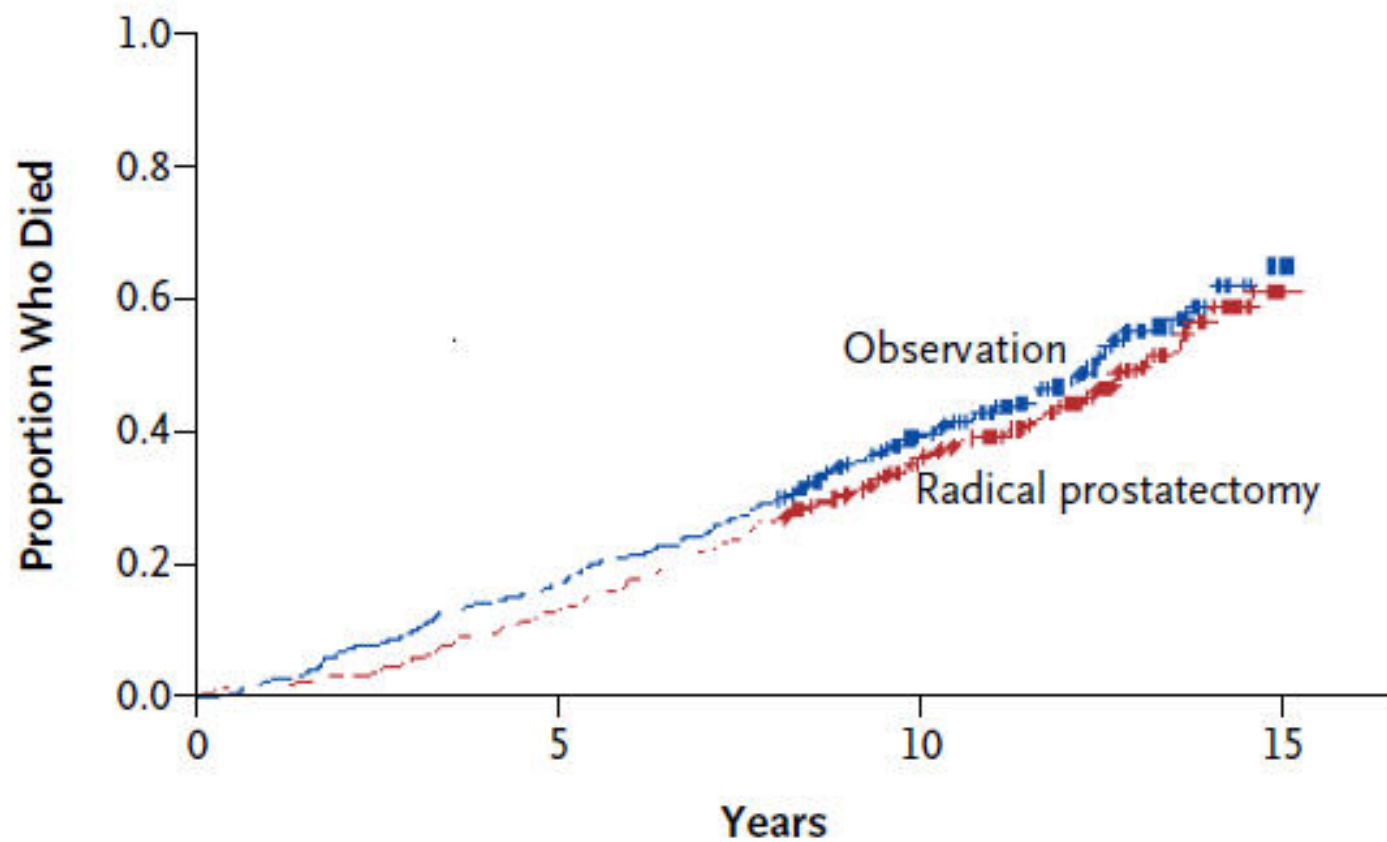

No. at Risk

Observation	367	341	315	288	258	176	106	26	0
Radical prostatectomy	364	352	329	300	267	187	126	36	0

B Death from Prostate Cancer



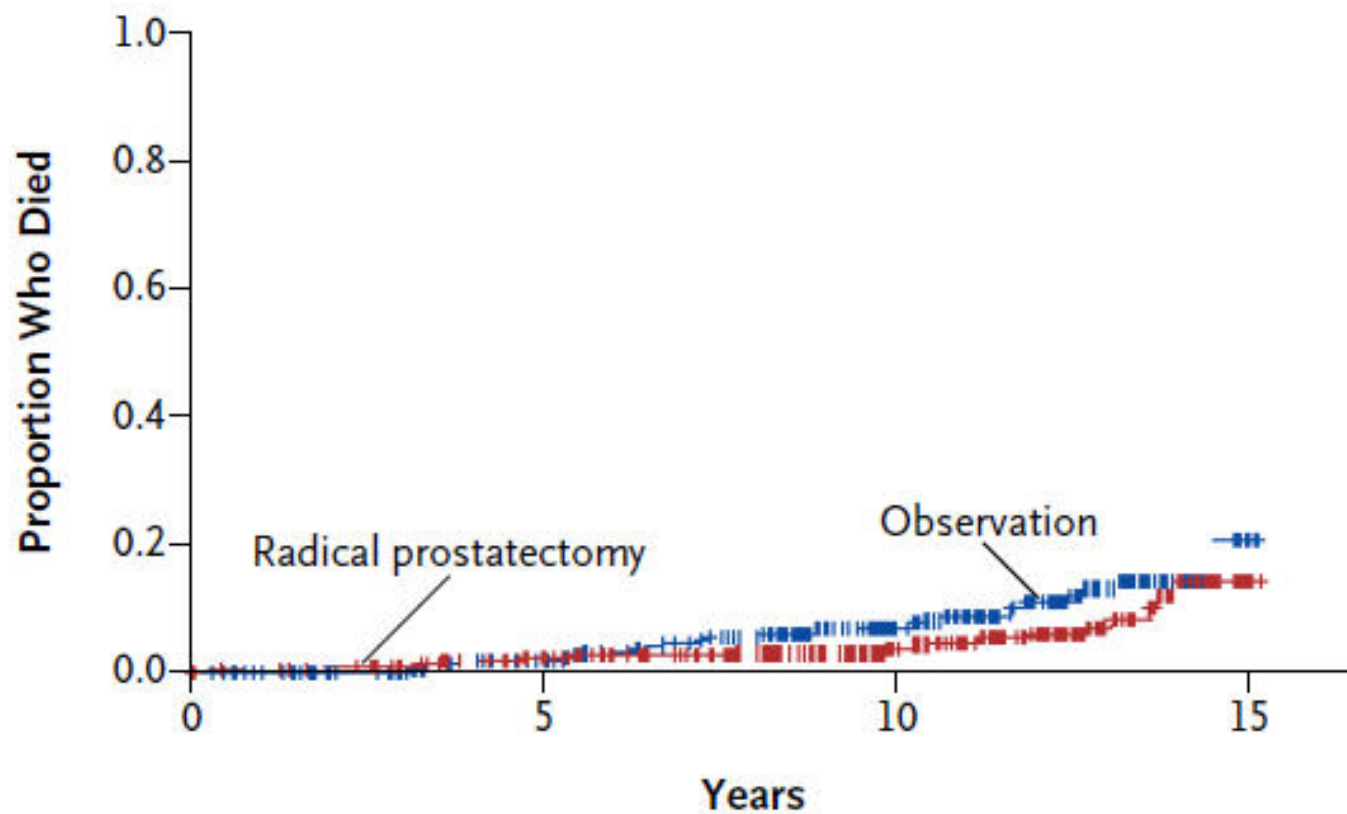

No. at Risk

Observation	367	341	315	288	258	176	106	26	0
Radical prosta- tectomy	364	352	329	300	267	187	126	36	0

Table 2. Patient-Reported Urinary, Erectile, and Bowel Dysfunction at 2 Years, According to Study Group.*

Dysfunction	Radical Prostatectomy	Observation	P Value
	<i>no./total no. (%)</i>		
Urinary incontinence†	49/287 (17.1)	18/284 (6.3)	<0.001
Erectile dysfunction‡	231/285 (81.1)	124/281 (44.1)	<0.001
Bowel dysfunction§	35/286 (12.2)	32/282 (11.3)	0.74

Summary

- Do not screen for prostate cancer with PSA
- When cancer discovered do not treat
- Is this the death of an entire medical specialty ?

How does a physician screen and detect prostate cancer ?

- DRE and **PSA**
- PSA leads to a blind, random 12 core prostate biopsy in the hopes you hit the cancer
- Often miss the lethal tumors and detect insignificant cancer

How does a physician screen and detect prostate cancer ?

- Prostate cancer is the only solid-organ tumor currently diagnosed without routine imaging in the hopes of accidentally “hitting” the tumor

Prostate Cancer Detection Rate

- 6 core biopsy
 - 20 to 30%
- 12 core biopsy
 - 27 to 40%



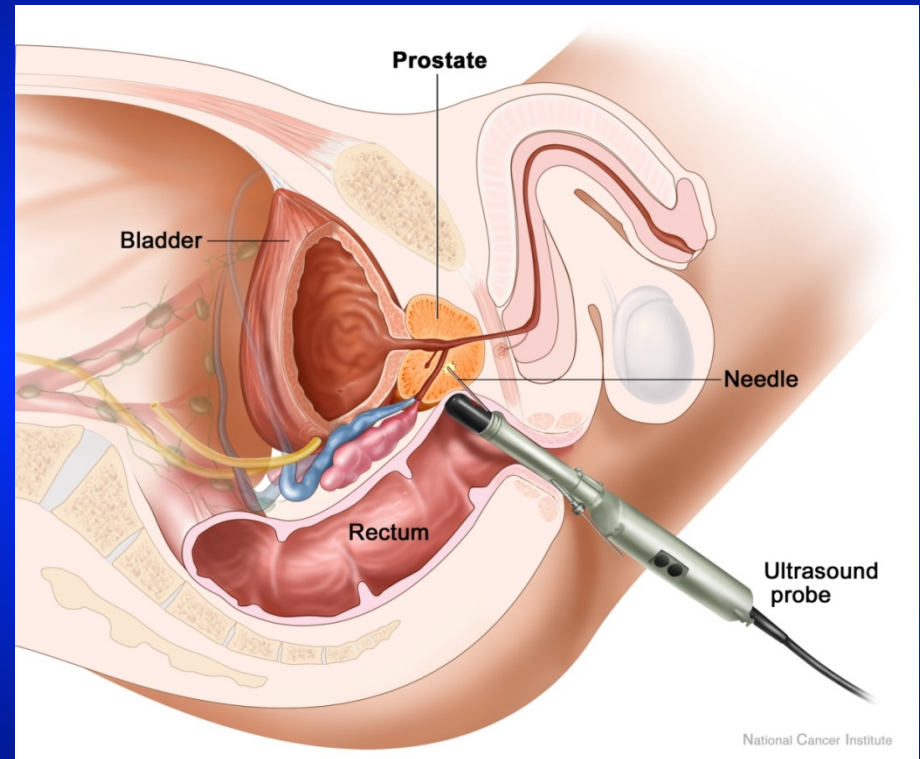

When the biopsy is negative ?

- “Physicians are frequently presented with the dilemma of a patient who has had one or more negative prostate biopsies yet continues to have an elevated PSA value or abnormal digital rectal examination of concern for prostate cancer.”

Imaging Cancer

- Other solid tumors are imaged and biopsied directed into the tumor
- Where was imaging for prostate cancer?

Trans Rectal Ultrasound (TRUS)

- Few urologists use TRUS to look for areas suspicious for cancer
- 60% of ultrasound-morphologically suspicious lesions are not cancer¹

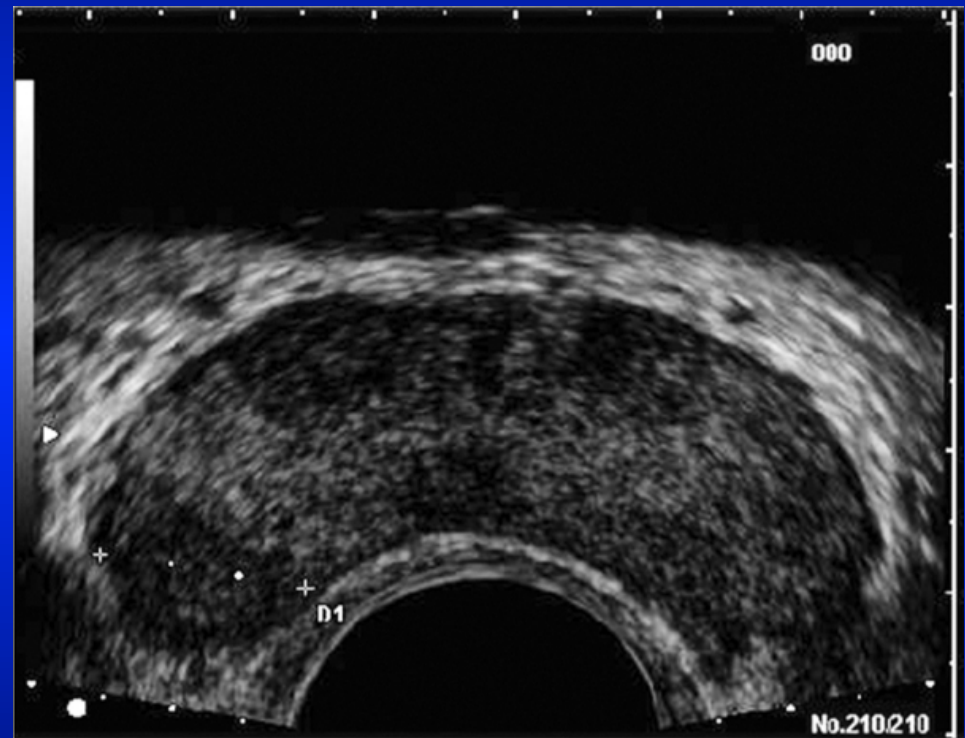

Wein et. al. Campbell-Walsh Urology. 9th ed. 2007:Philadelphia, PA

1-Loch, T. et al., Transrectal ultrasound-guided biopsy of the prostate: random sextant versus biopsies of sono-morphologically suspicious lesions, *World J. Urol*, **22**: 357-360, 2004

MRI of the Prostate

- High resolution imaging of the prostate
- Old Technology
- New Technology

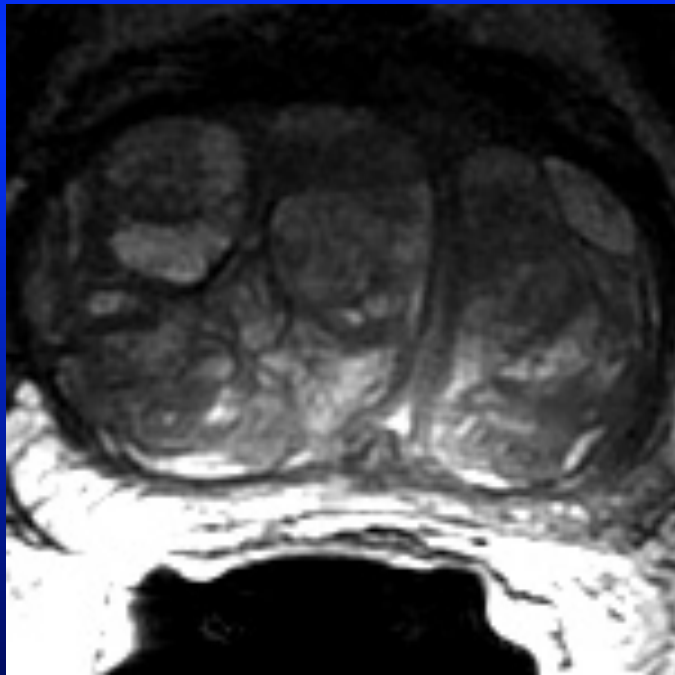

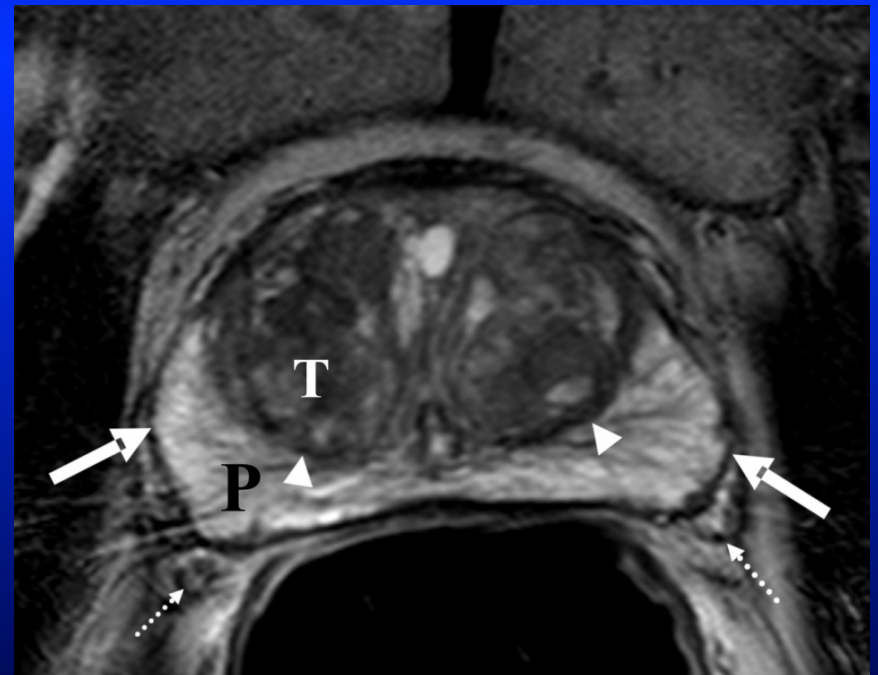

Prostate MRI Anatomy



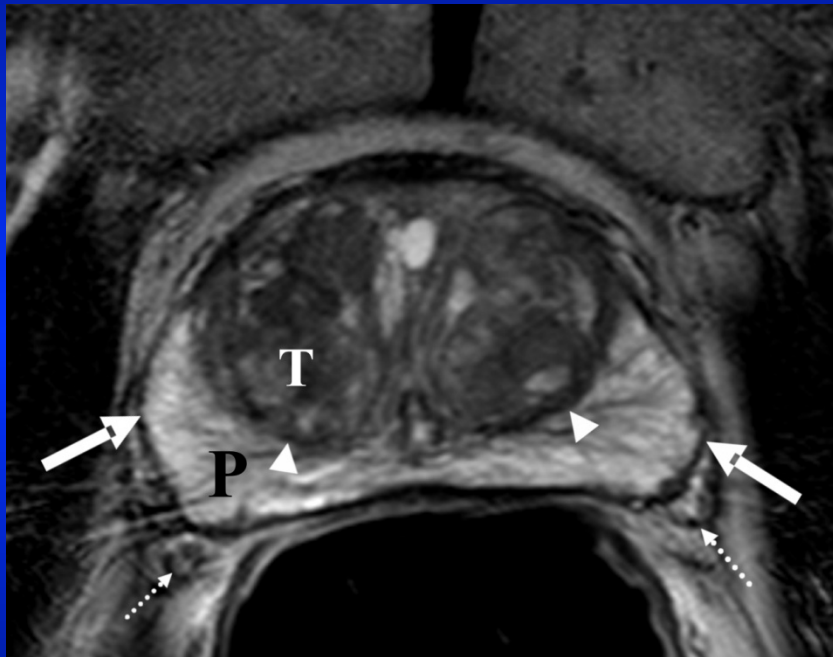

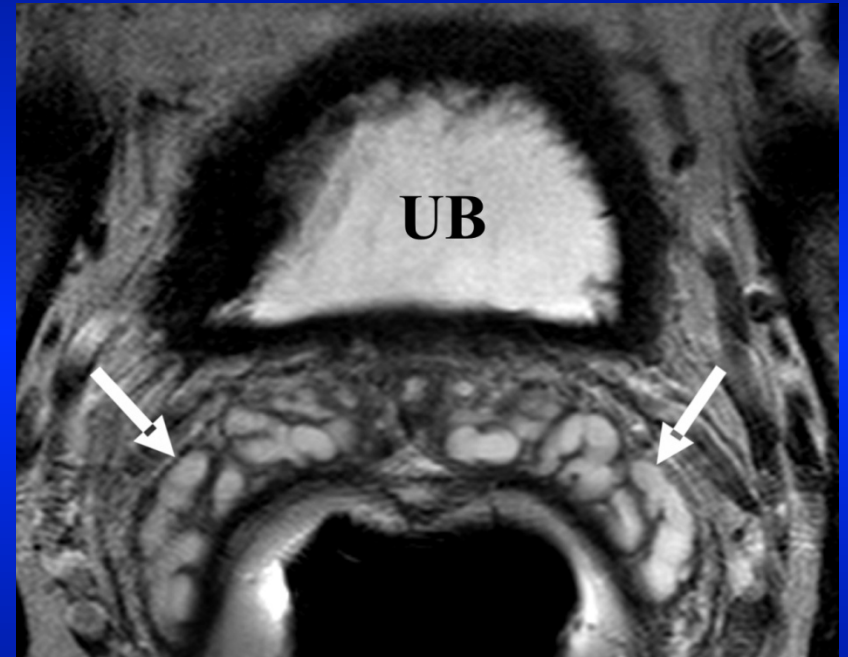

Axial T2 weighted MR images

Prostate MRI Anatomy

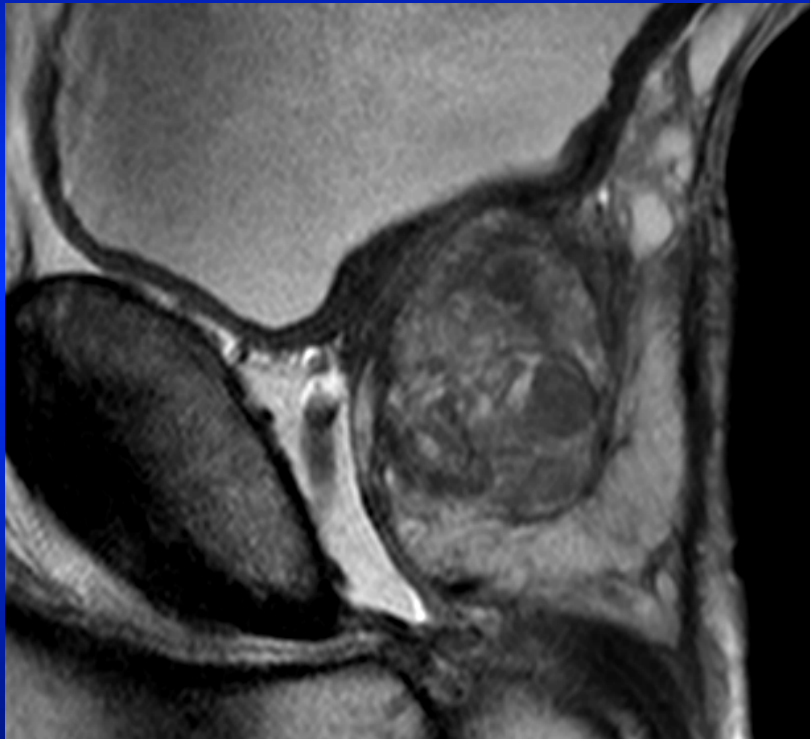

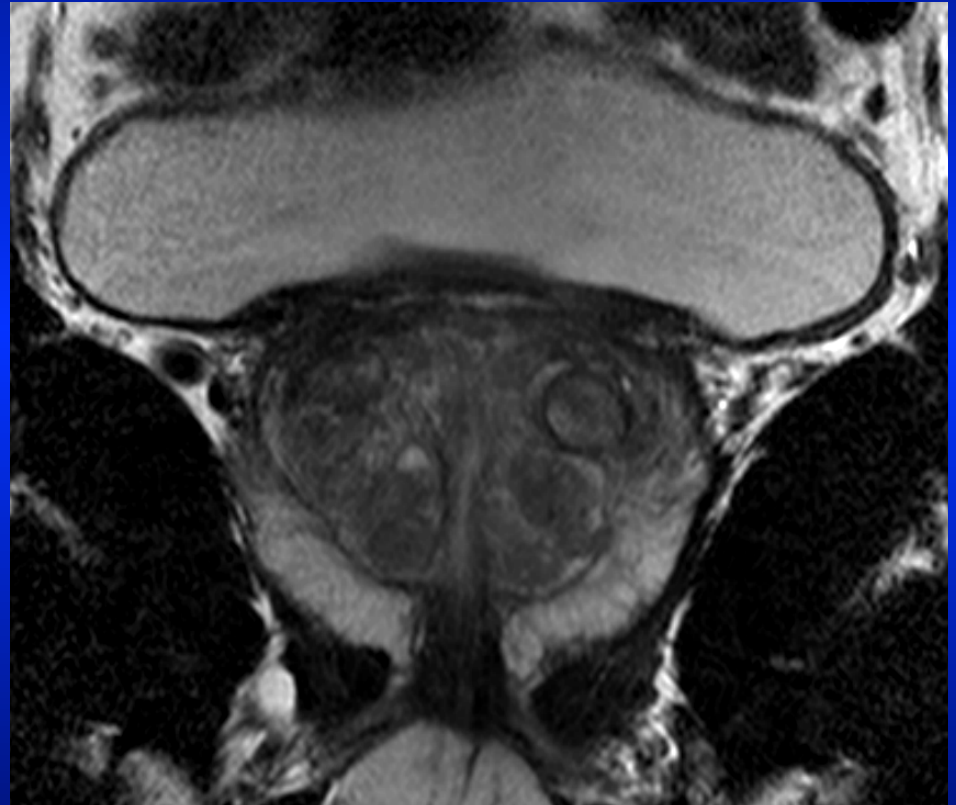

**Sagittal and coronal T2
weighted MR images**

Multi-parametric 3Tesla endorectal MR Imaging of the prostate



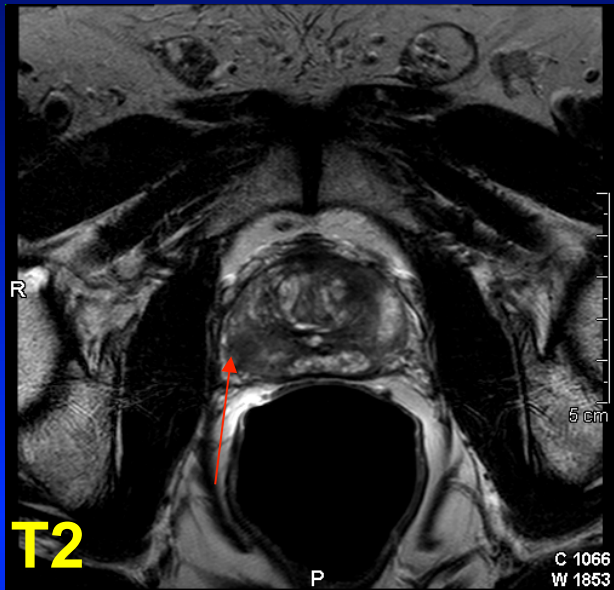

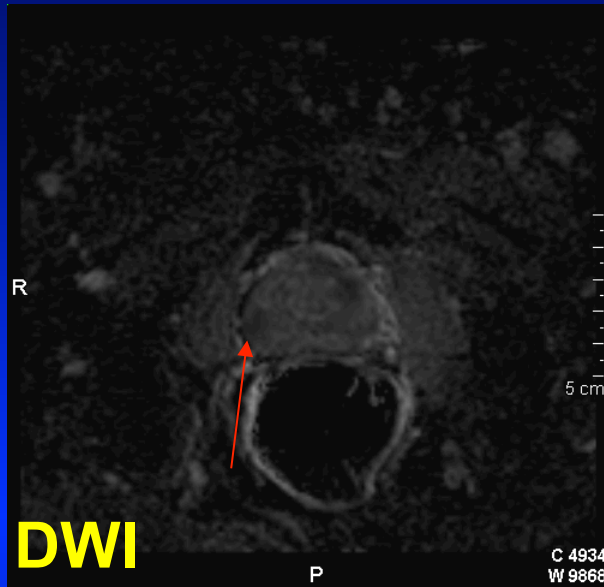

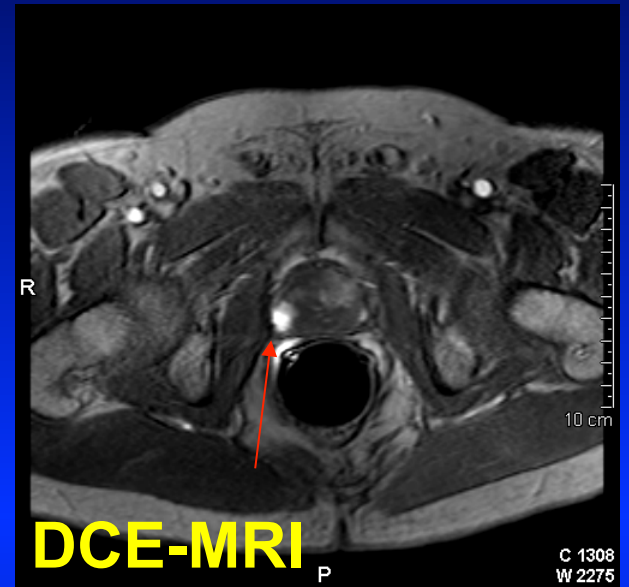

Spectroscopy



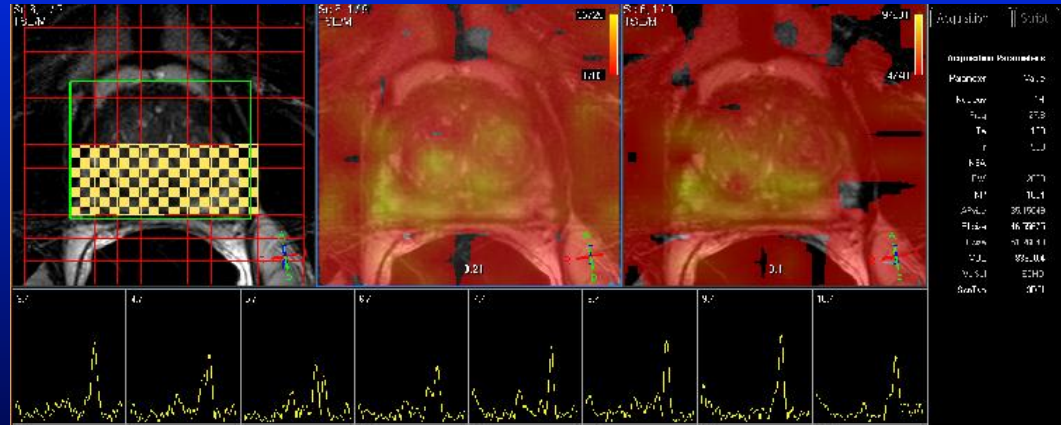

Multiparametric Prostate MRI

- Magnet Strength
 - 1.5 Tesla vs 3 Tesla
- Coil
 - Endorectal Coil, Body Surface Coil, or Both
- Parameters
 - T2W
 - DWI
 - DCE
 - MRS

Multi-Parametric Prostate MRI

- T2W
- **Diffusion Weighted (DWI- ADC map)**
- DCE-MRI
- MRS

Diffusion Weighted MRI

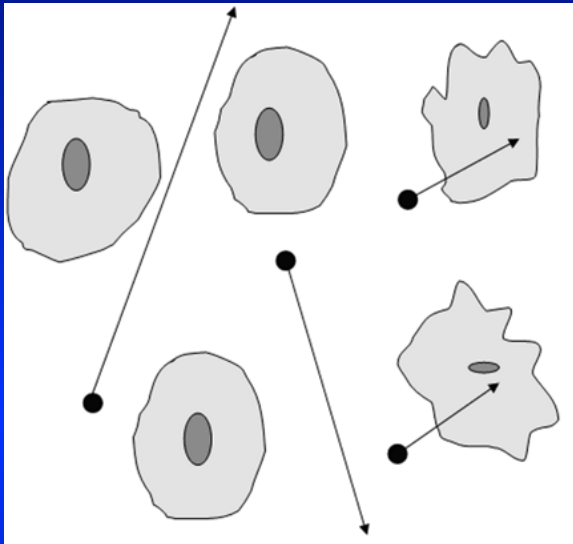

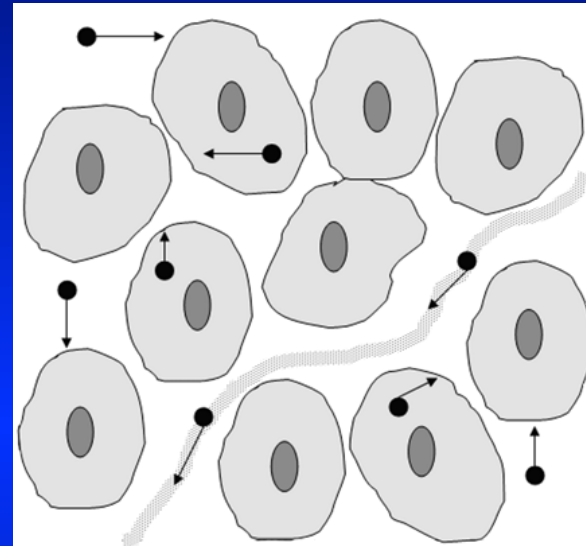

- Evaluates the Brownian motion of free water within tissue
- Tissue diffusion is restricted with
 - increased cellularity
 - indication of prostate cancer
 - can correlate with gleason grade

53 y.o. male with a PSA of 20 ng/mL



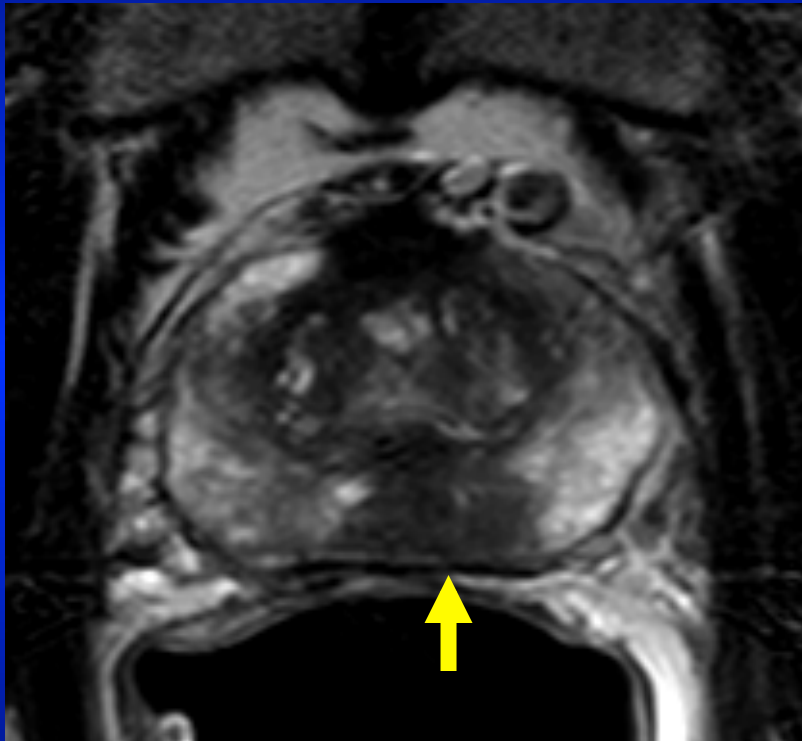

T2W

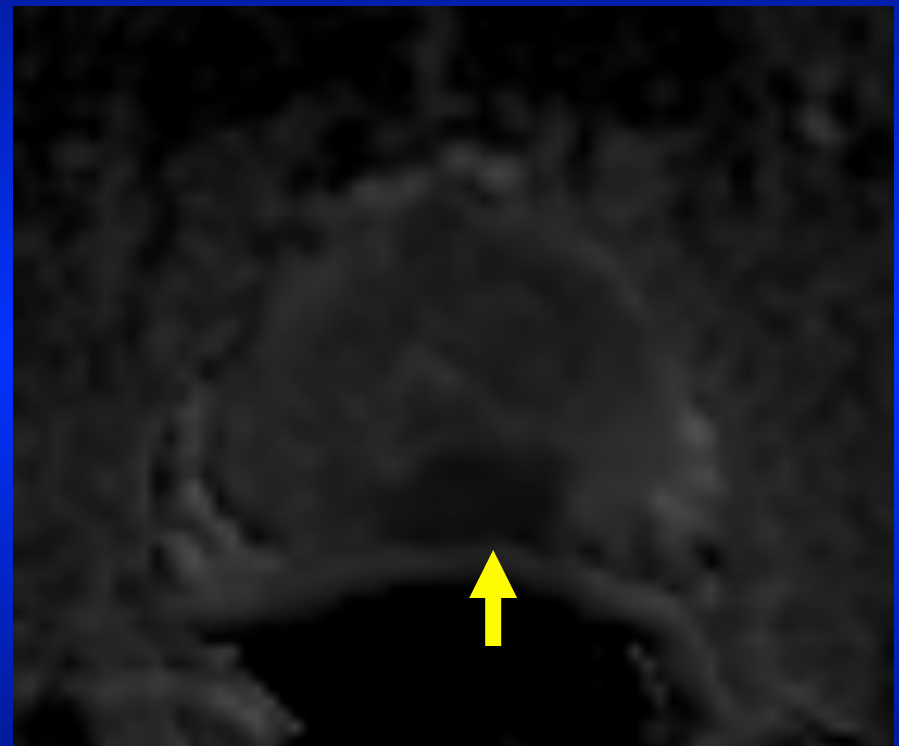

DWI- ADC map

Multi-Parametric Prostate MRI

- T2W
- Diffusion Weighted (DWI- ADC map)
- **Dynamic Contrast Enhanced (DCE)**
- MRS

Dynamic Contrast Enhanced (DCE-MRI)

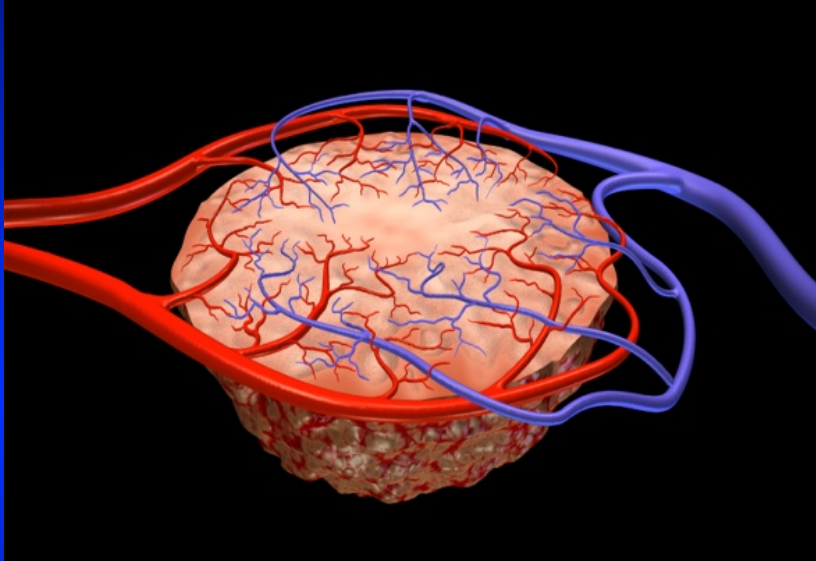

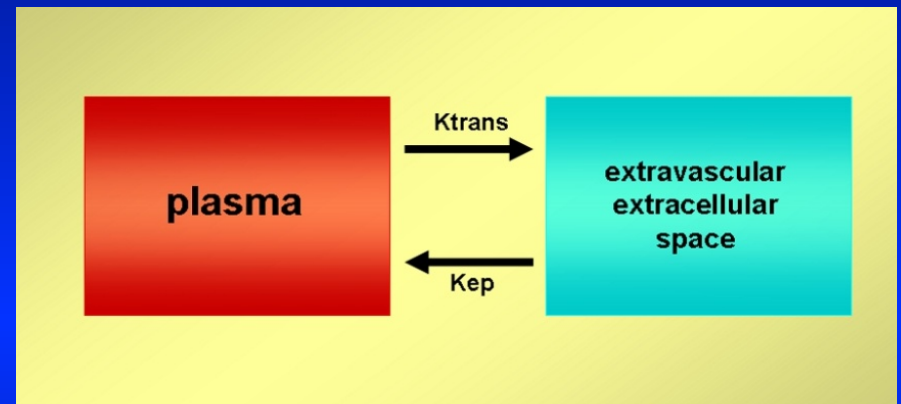

- Evaluates the vascularity of tumors
- Fast MR scanning sequences combined with the rapid administration of LMW Gd
- Prostate cancers show early and rapid enhancement and early washout

53 y.o. male with a PSA of 20 ng/mL



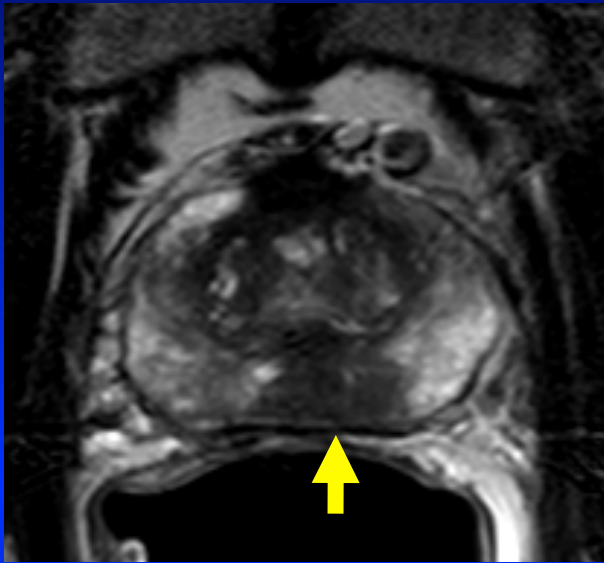

T2 weighted



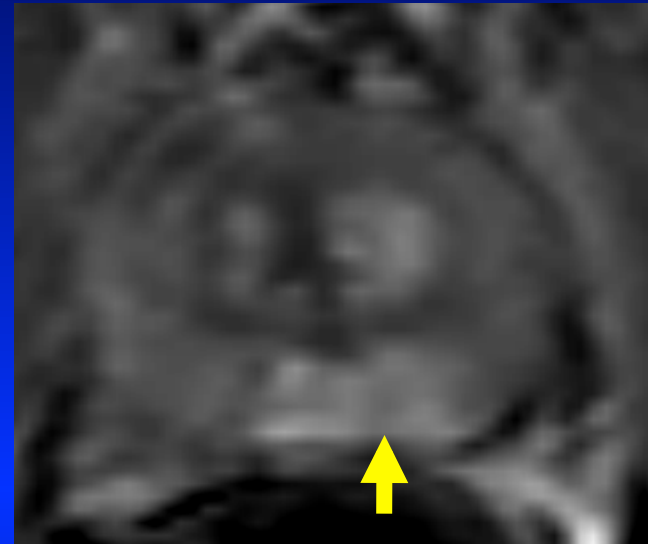

Raw DCE image



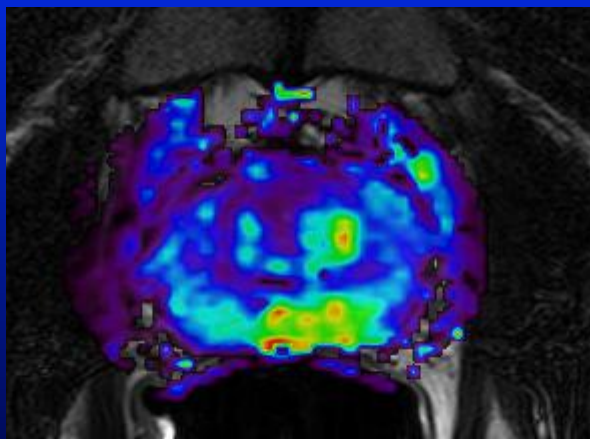

Ktrans map

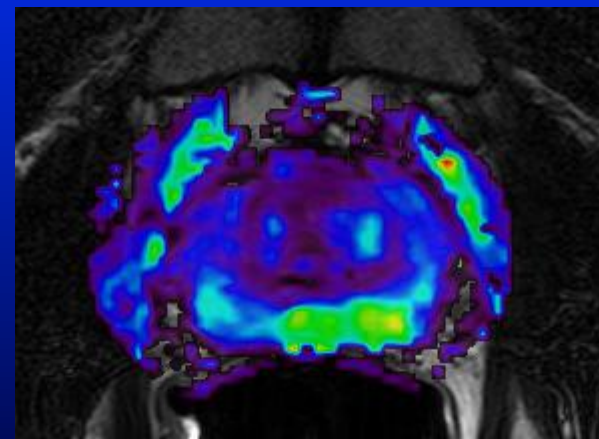

Kep map

Multi-Parametric Prostate MRI

- T2W
- Diffusion Weighted (DWI- ADC map)
- DCE-MRI
- Spectroscopy (MRS)

MR Spectroscopy (MRS)

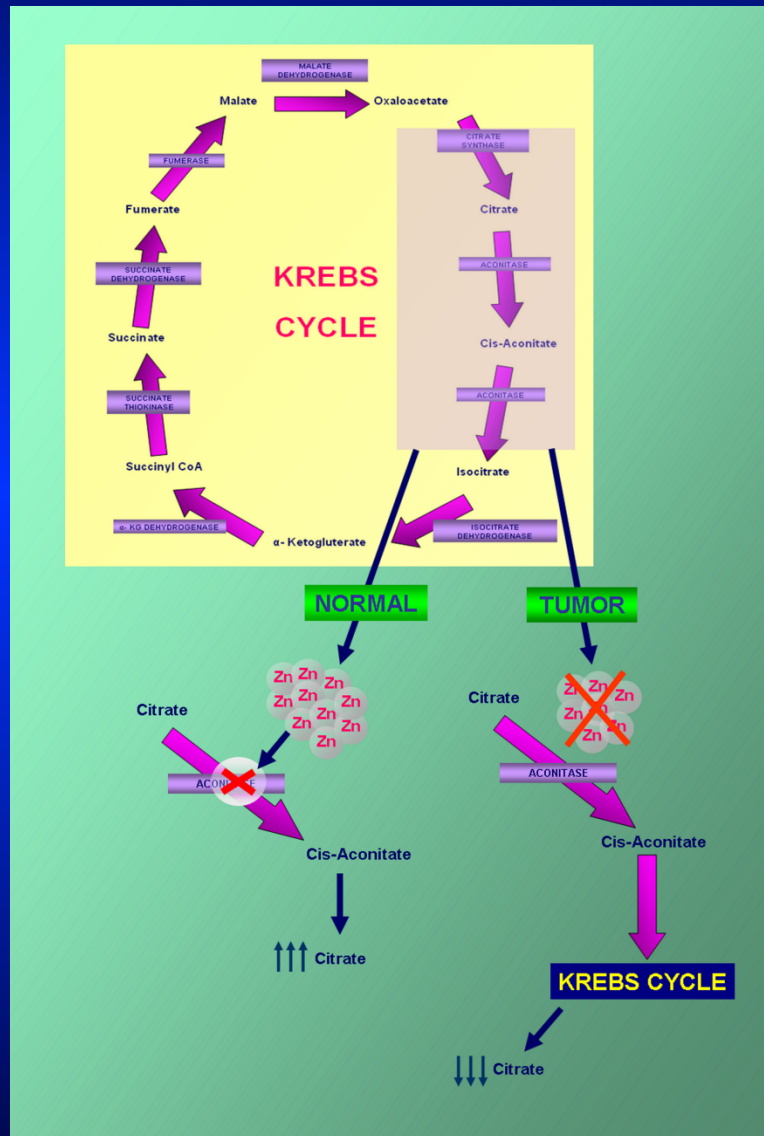

- Provides information about the cellular metabolites within the prostate gland by displaying the relative concentrations of some chemical compounds such as citrate, choline and creatine
- Normal prostate: citrate>>>>choline
- Prostate cancer: citrate↓ choline↑
- ↑choline level is related to increased cell turnover

53 y.o. male with a PSA of 20 ng/mL



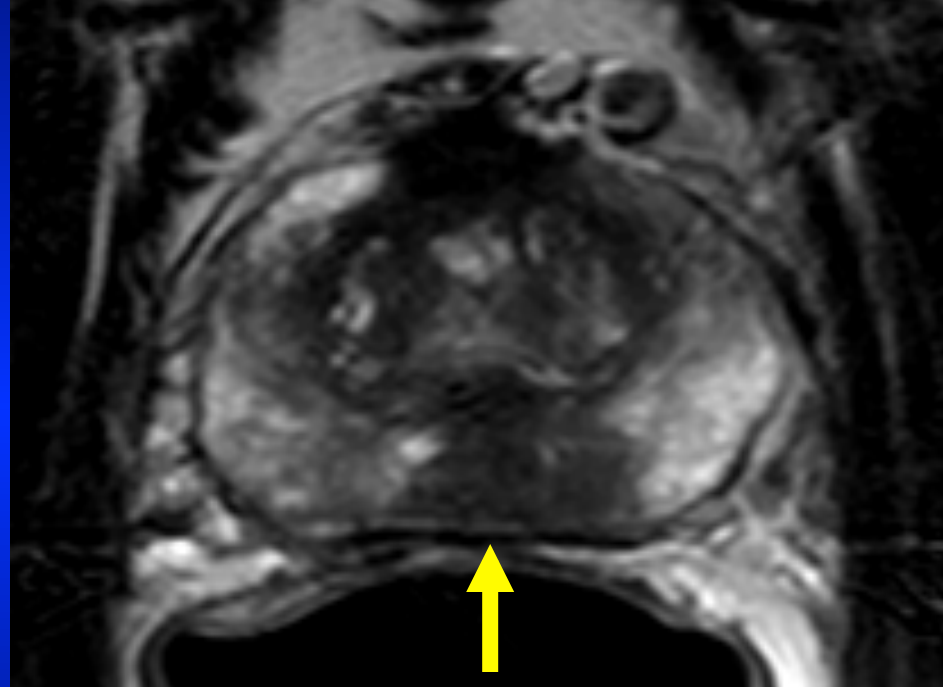

53 y.o. male with a PSA of 20 ng/mL



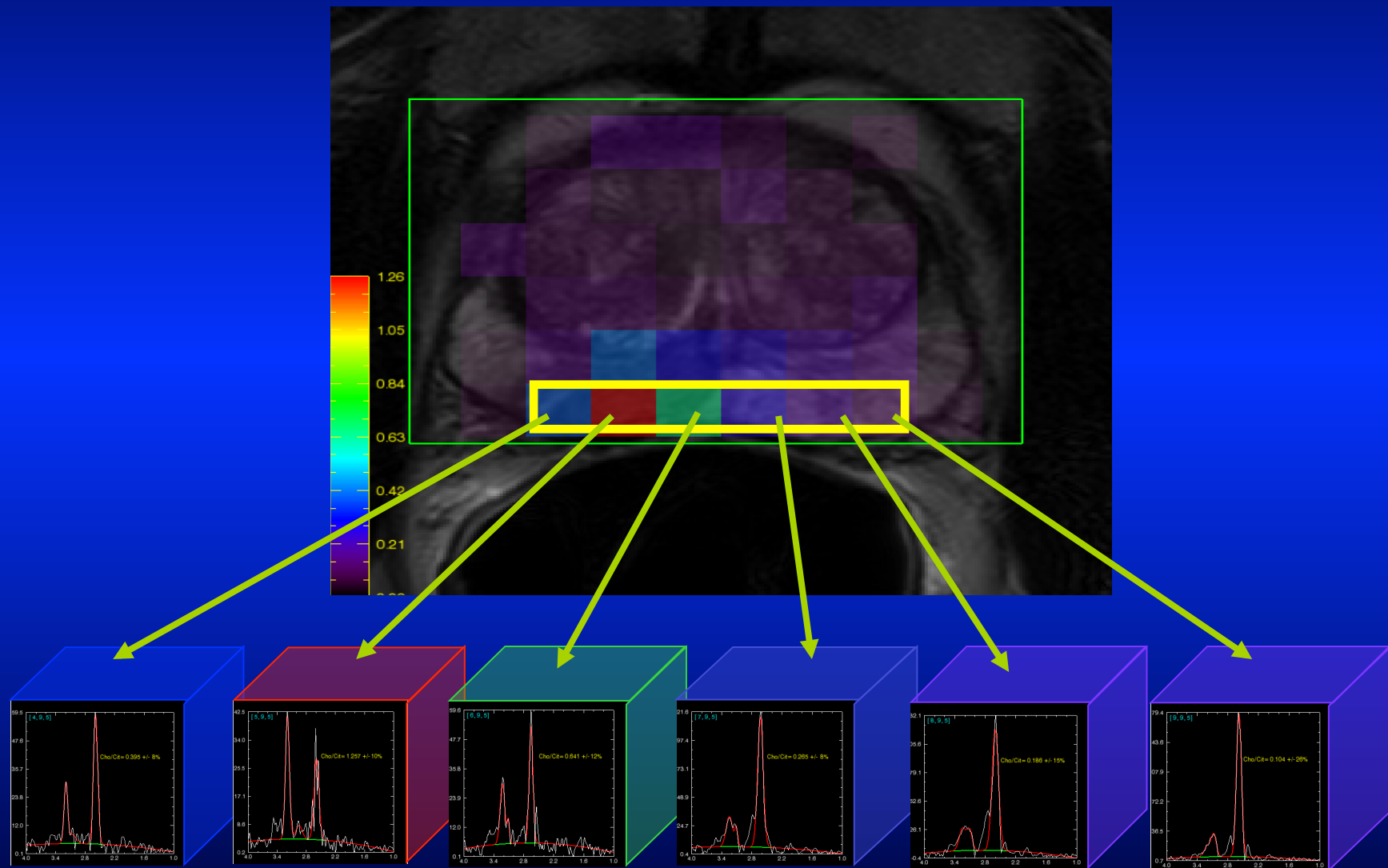

53 y.o. male with a PSA of 20 ng/mL



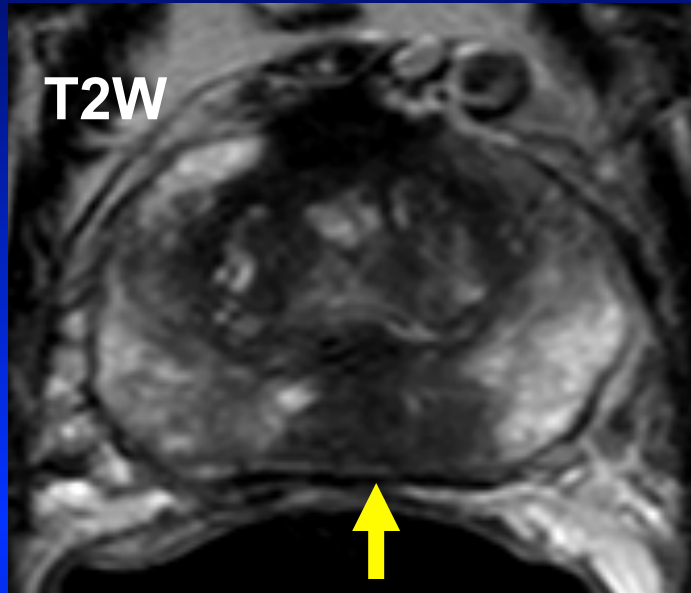

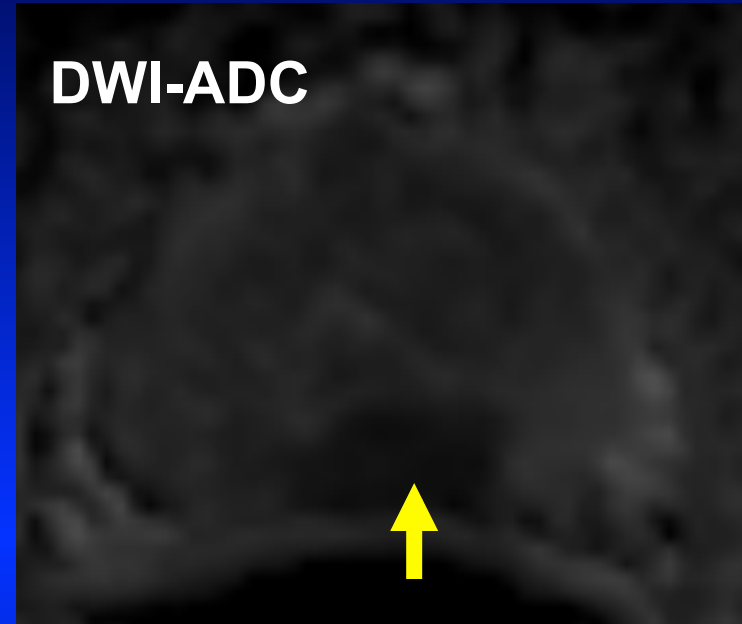

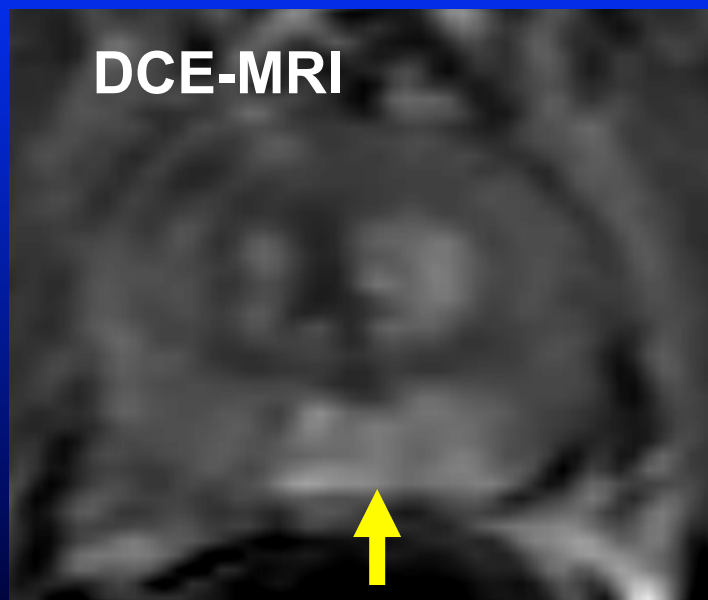

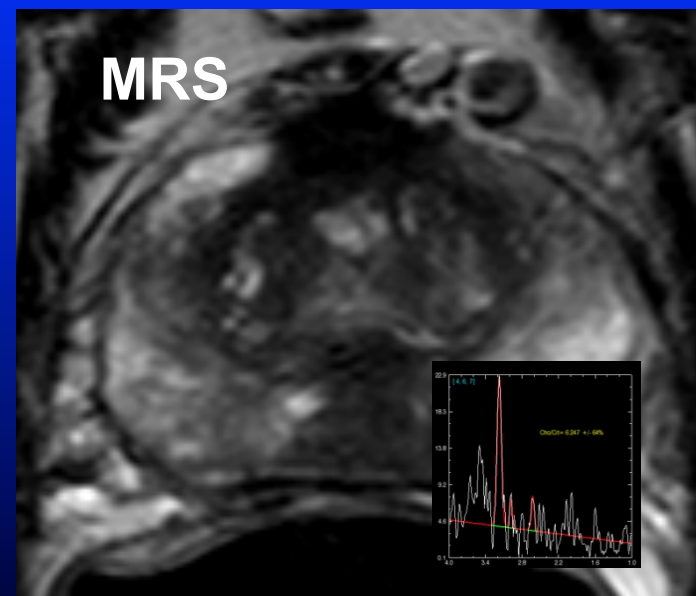

Findings of MRI modality				Result
<i>T2W</i>	<i>DWI</i>	<i>DCE-MRI</i>	<i>MRS</i>	
—	—	—	—	Negative
+	—	—	—	Low suspicious
—	+	—	—	Low suspicious
+	+	—	—	Low suspicious
+	—	+	—	Low suspicious
+	—	—	+	Low suspicious
—	+	+	—	Low suspicious
—	+	—	+	Low suspicious
+	+	+	—	Moderate suspicious
+	—	+	+	Moderate suspicious
—	+	+	+	Moderate suspicious
+	+	+	+	High suspicious

NIH scoring system used for MRI evaluation

MRI and Histology Correlation for prostate cancer

Protocol 04-CC-0109: Comprehensive Prostate MRI for the Evaluation of Prostate Cancer at 3.0T

Men undergo multi-parametric 3T endorectal coil MRI prior to radical prostatectomy

Prostate is whole mount sectioned and compared to MR's axial images

Prostate Cancer Localization with 3T erMRI: Correlation with Whole-Mount Histopathological Specimens



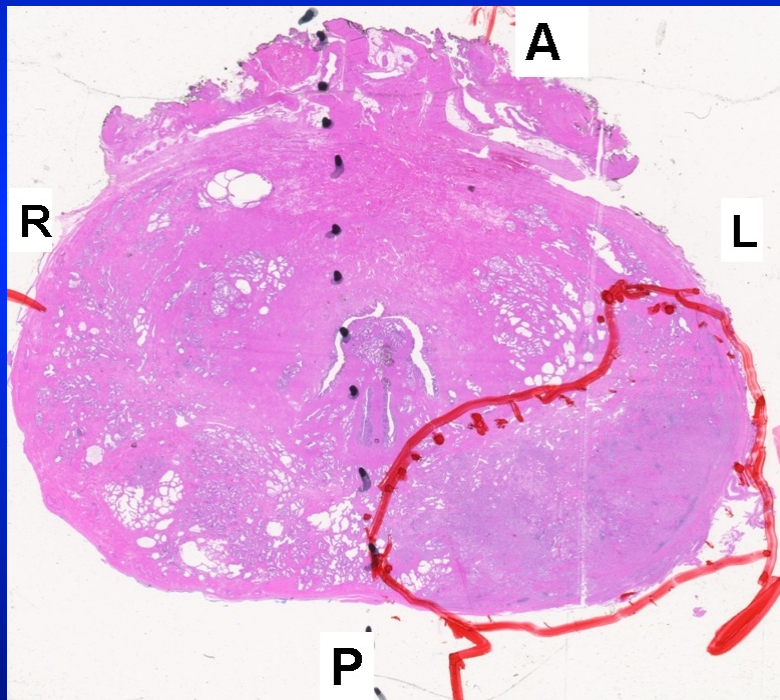

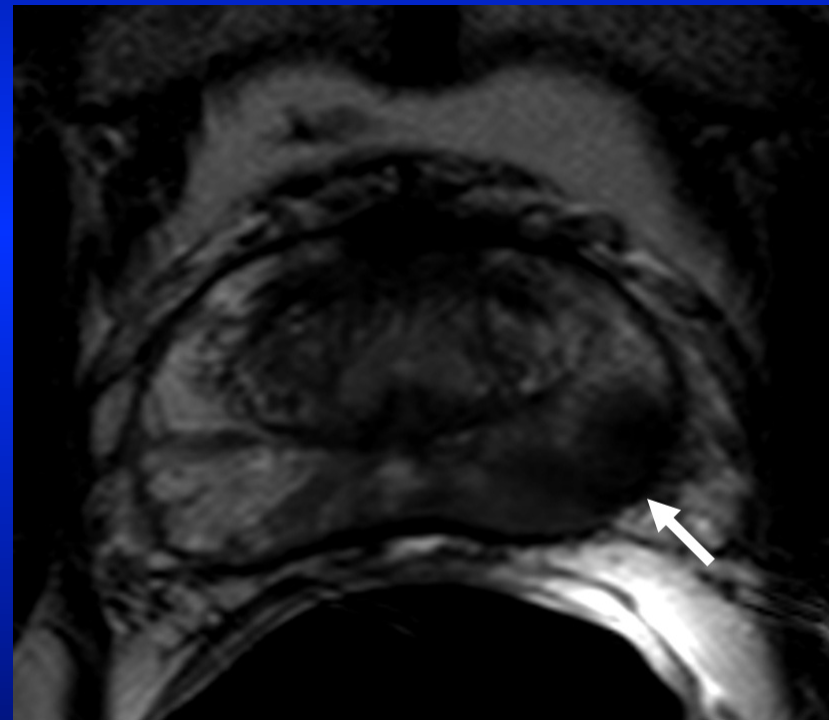

Robotic Radical Prostatectomy



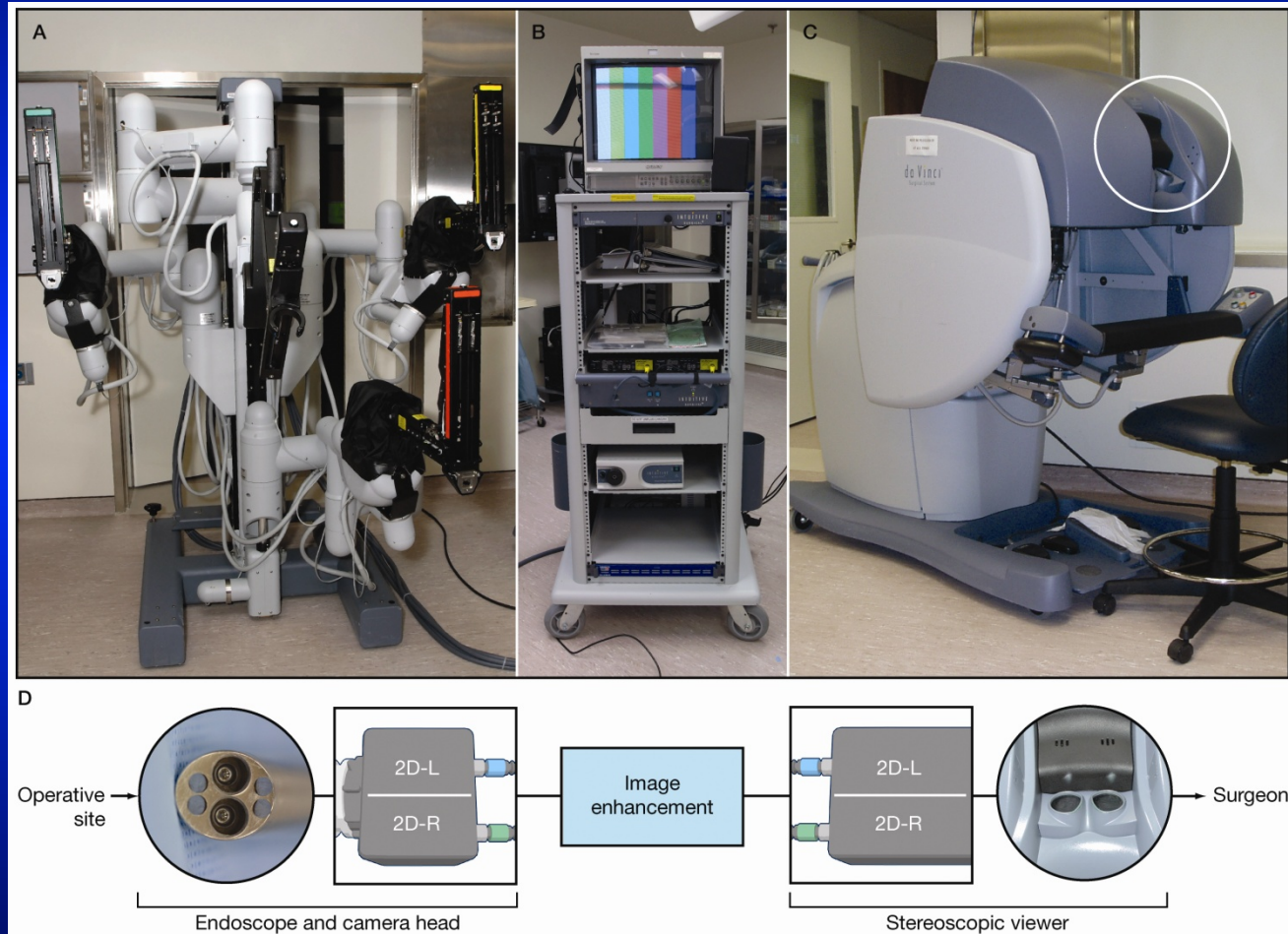

MRI / Path Correlation



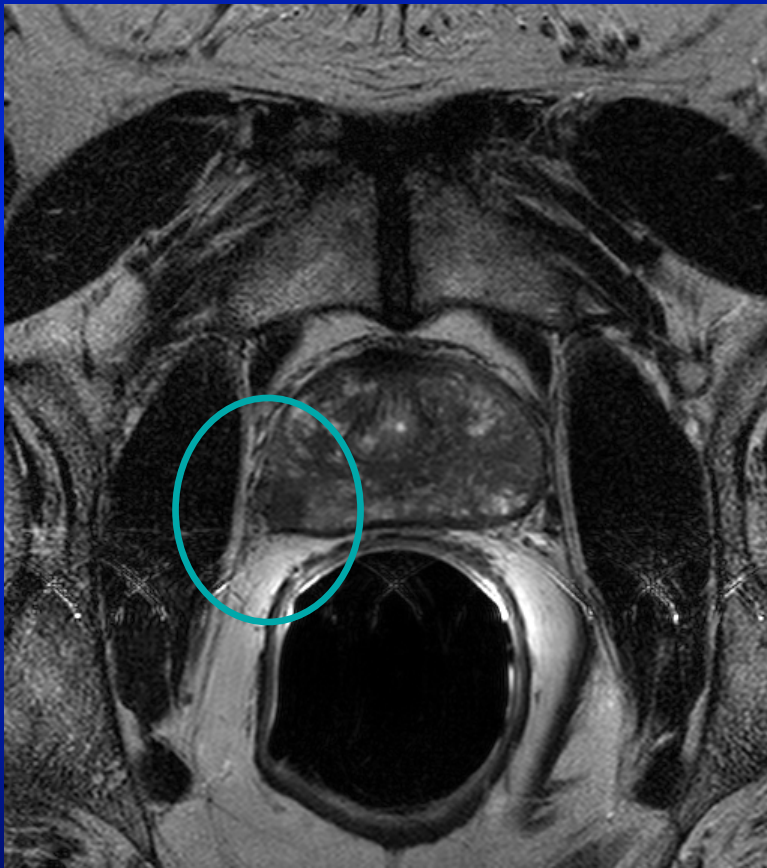

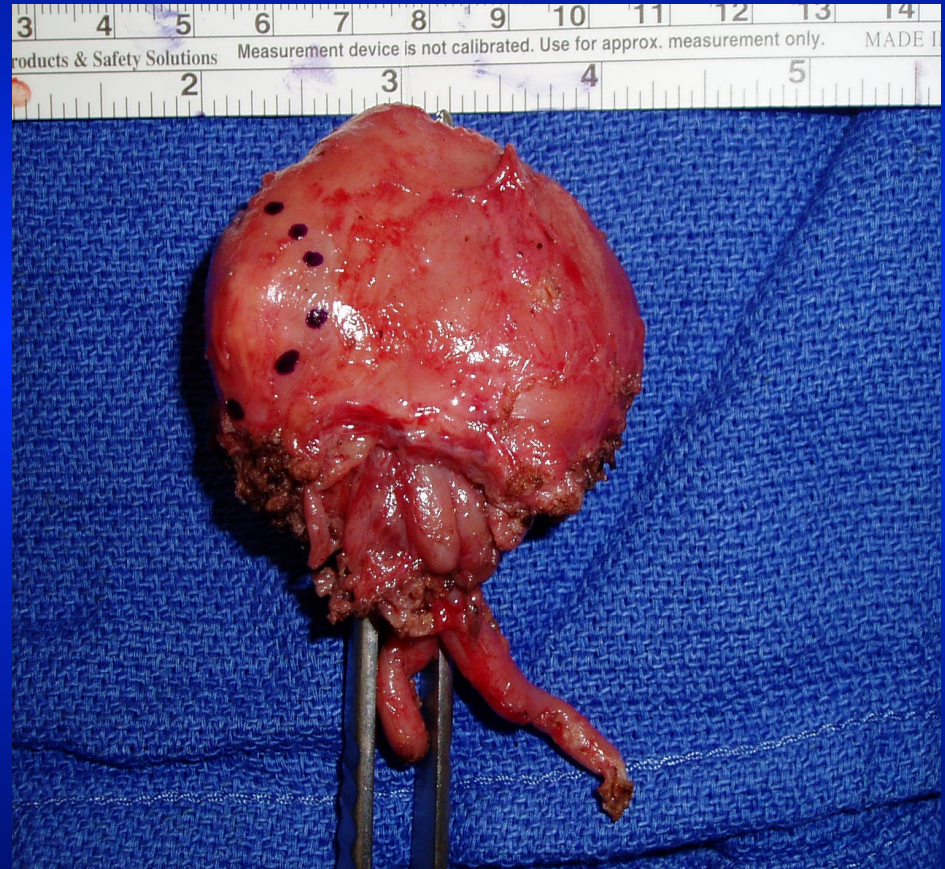

58-year-old male, PSA=7 ng/mL



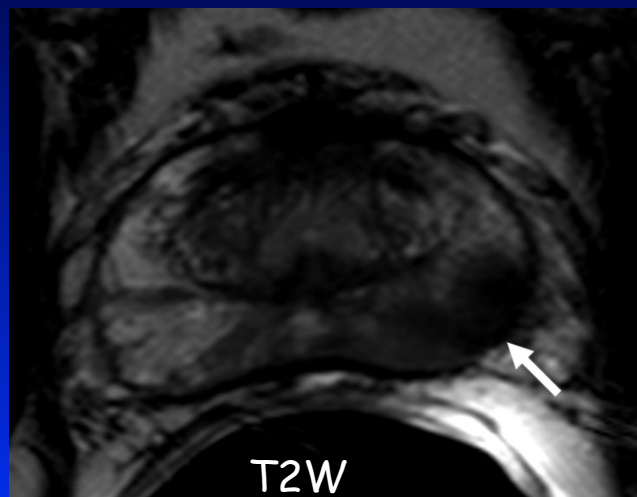

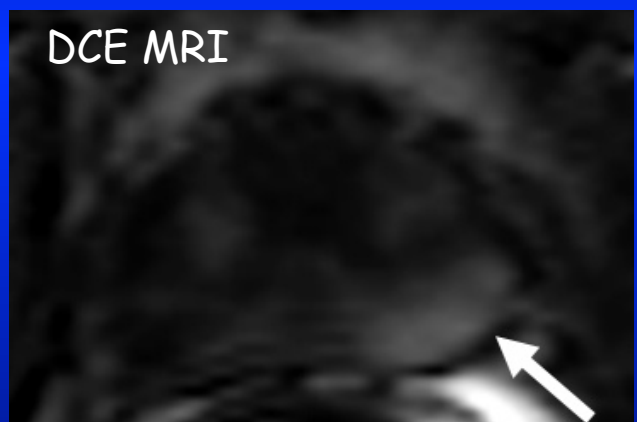

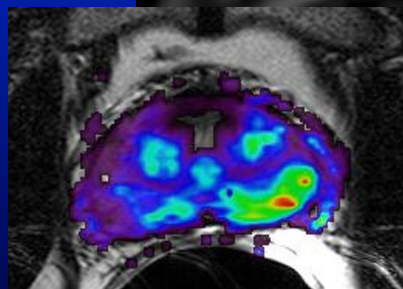

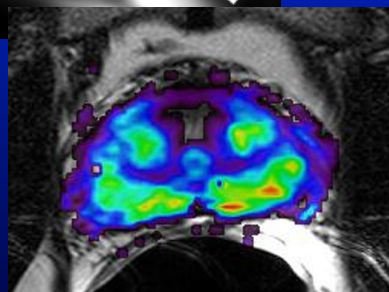

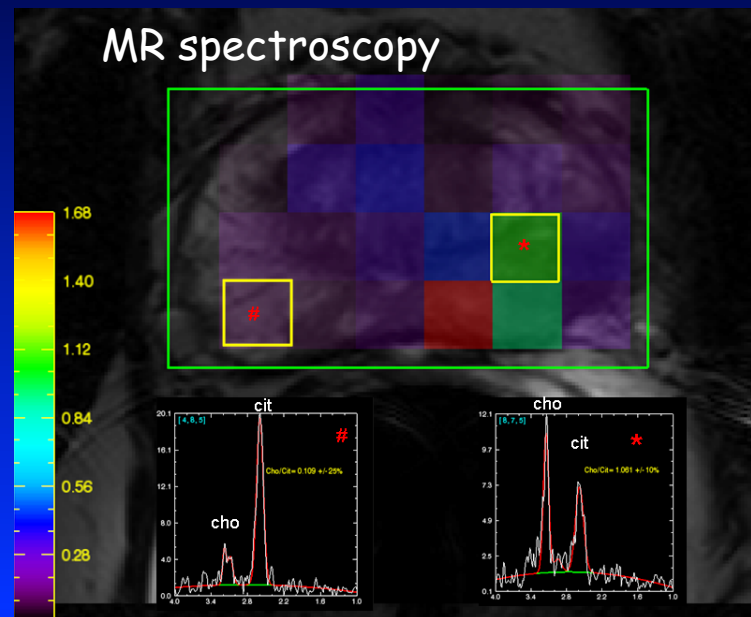

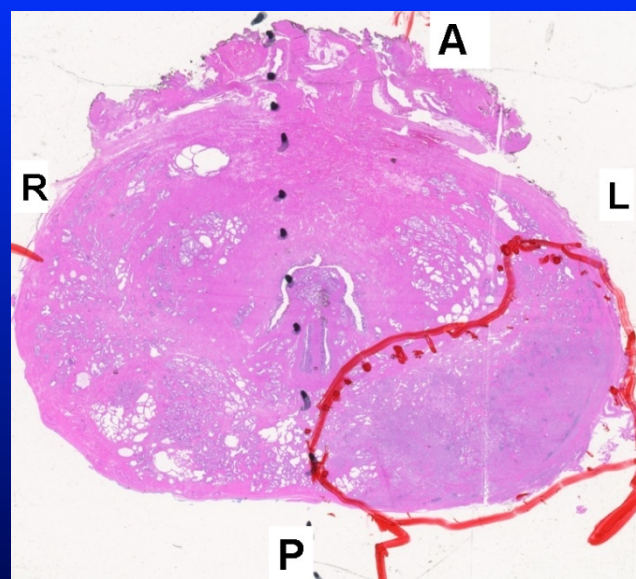

Prostate Segmentation

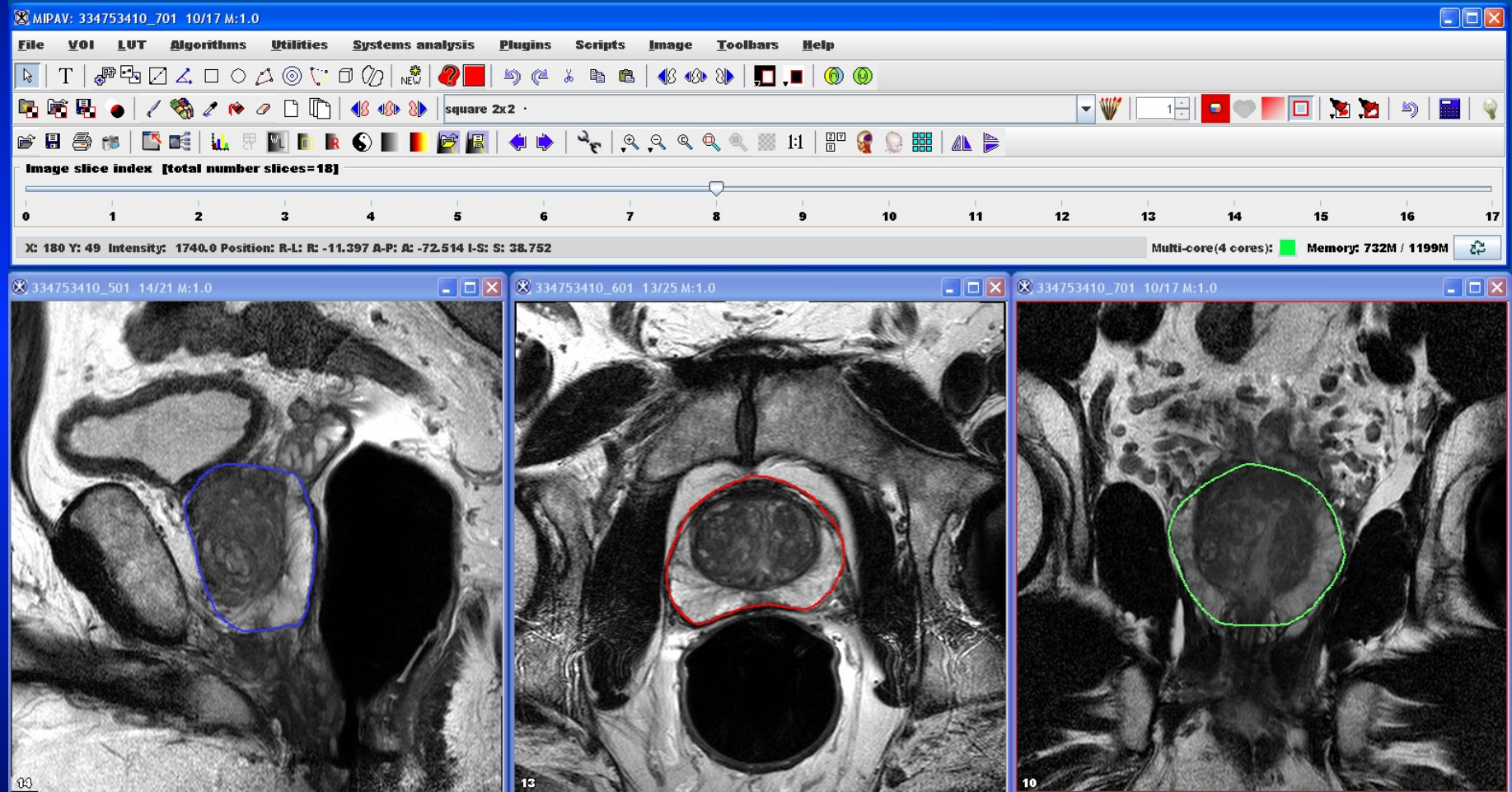

3D Modeling

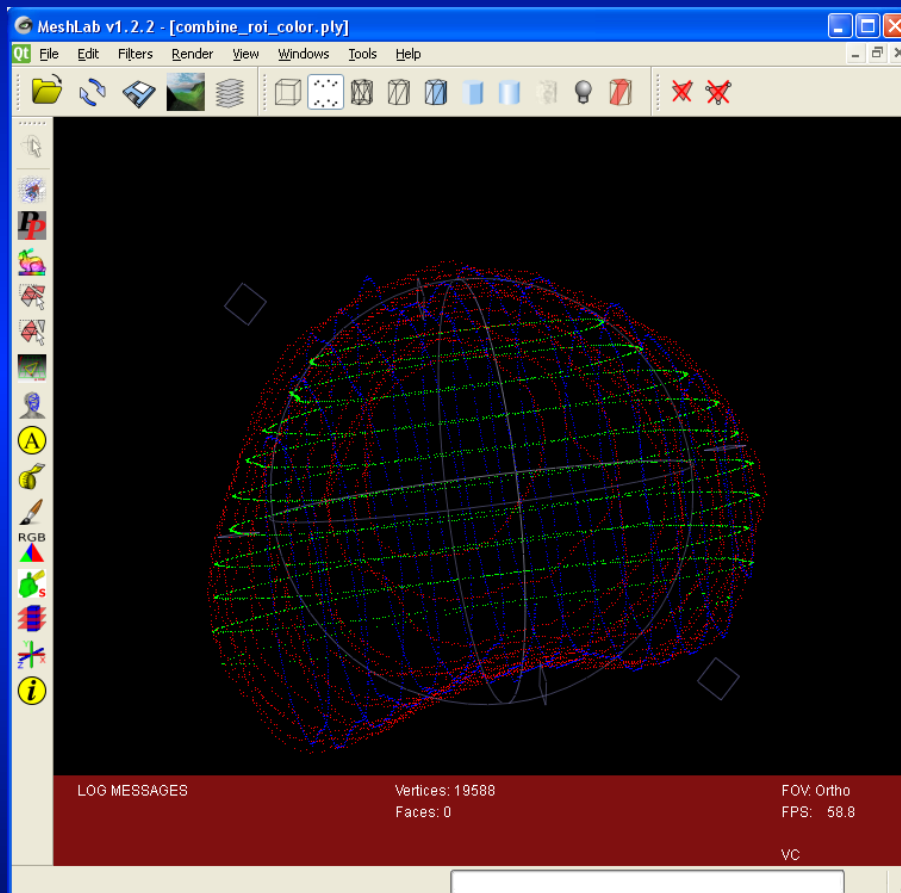

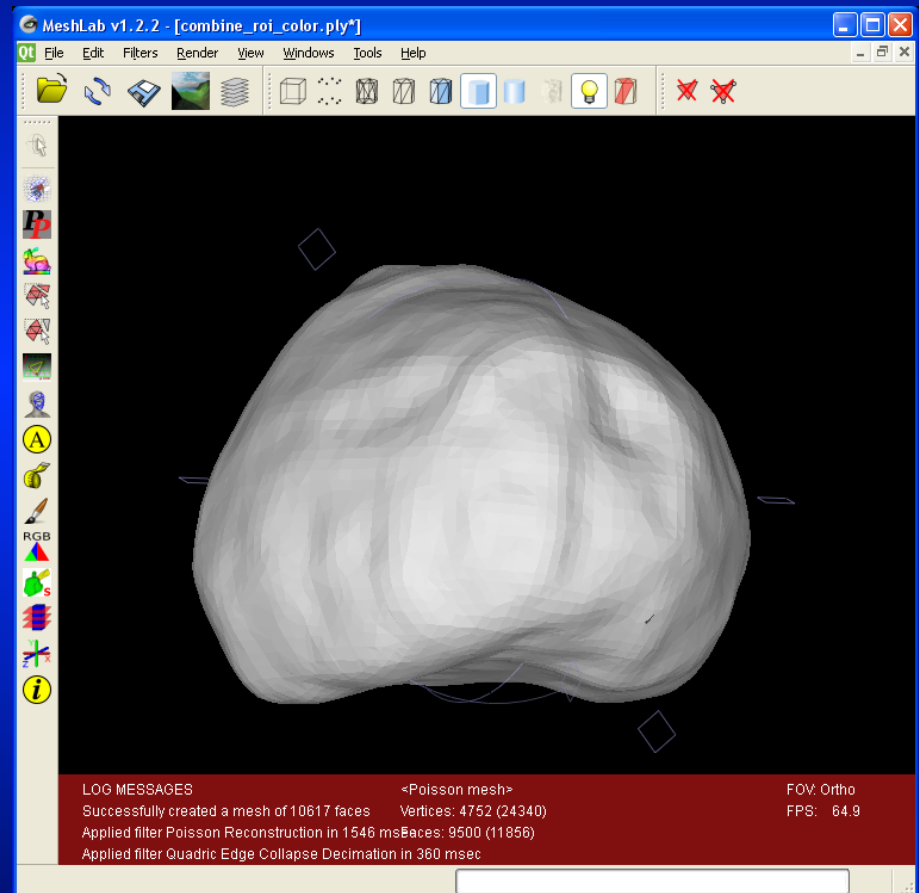

Prostate Mold

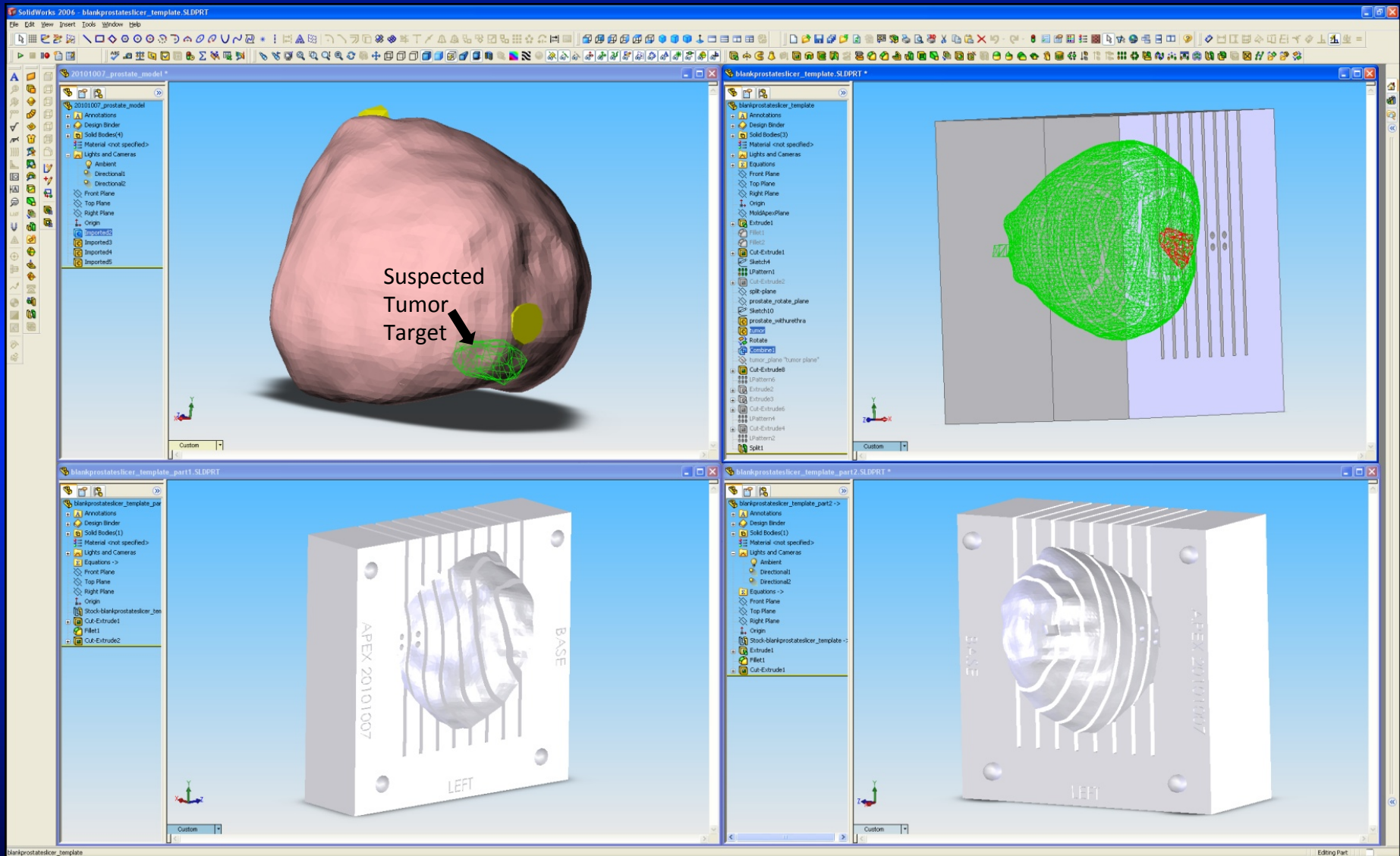

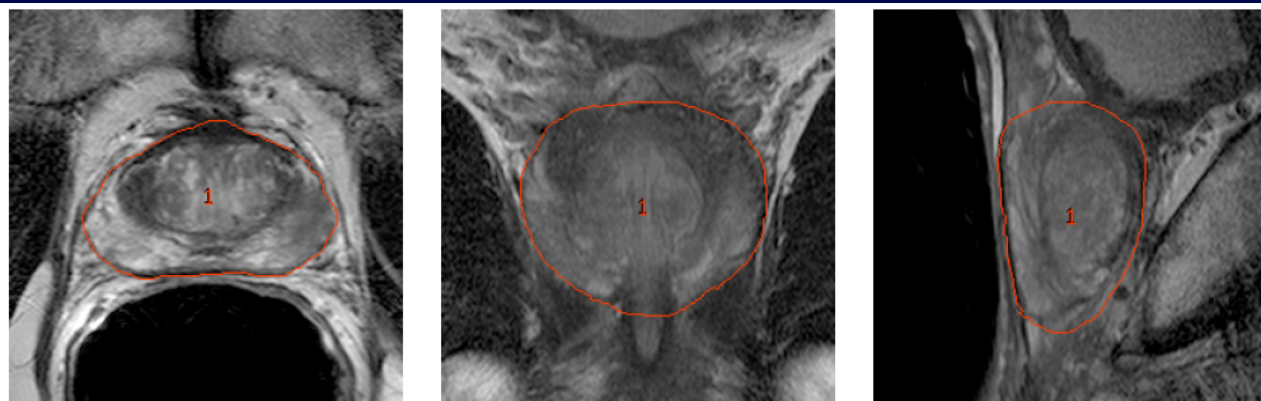

Shah V, et al. Rev Sci Instrum. 2009;80:104301.



Fresh Tissue Procurement



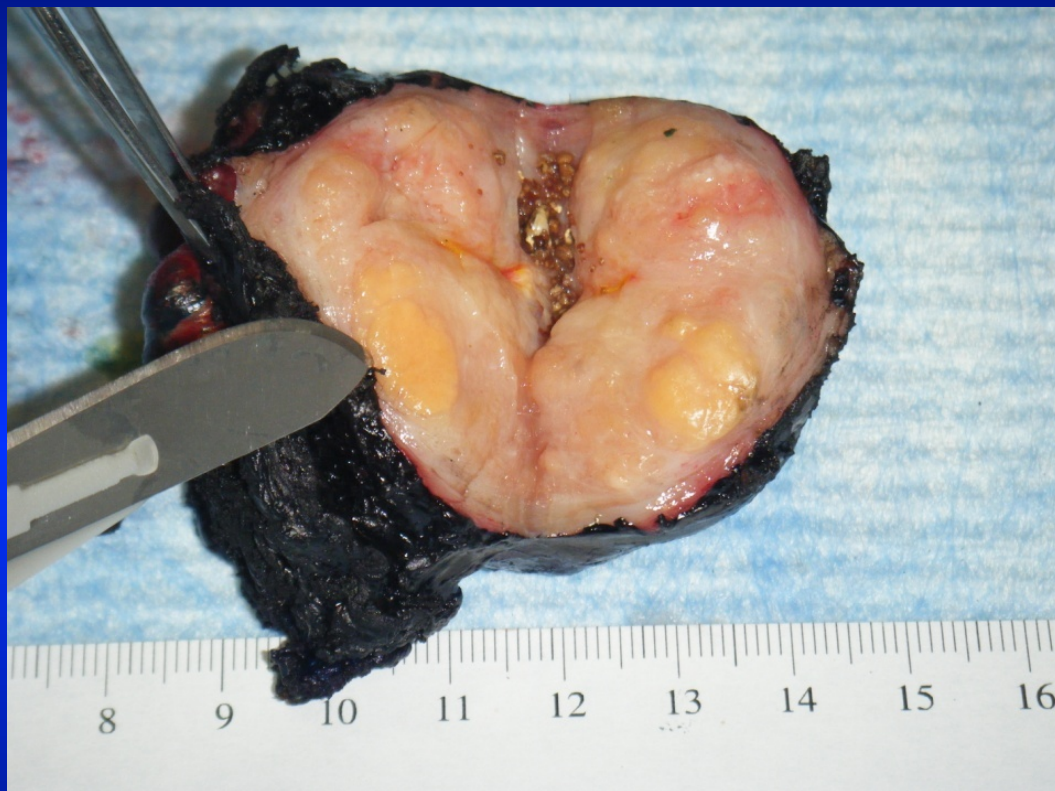

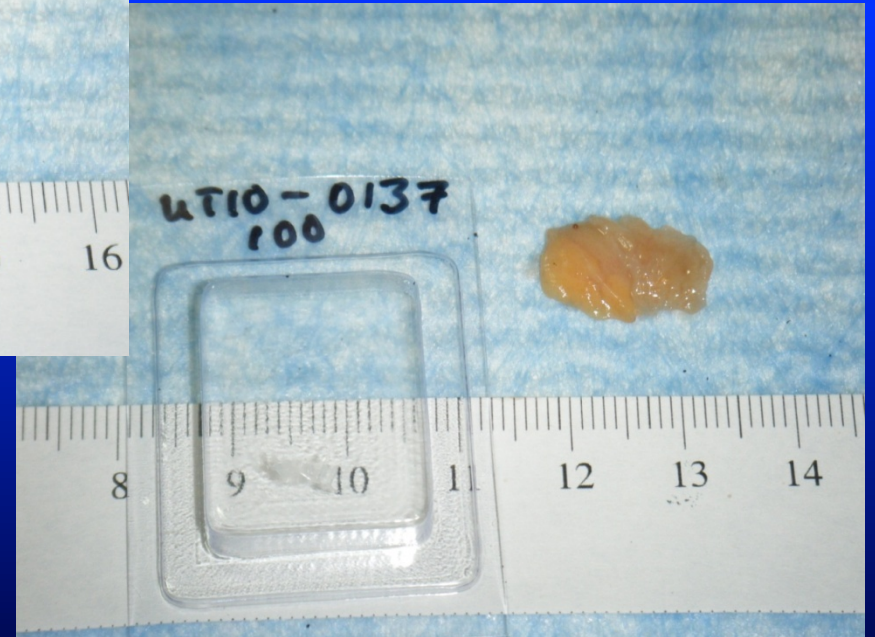

Univ of Mich Tumor Sequencing



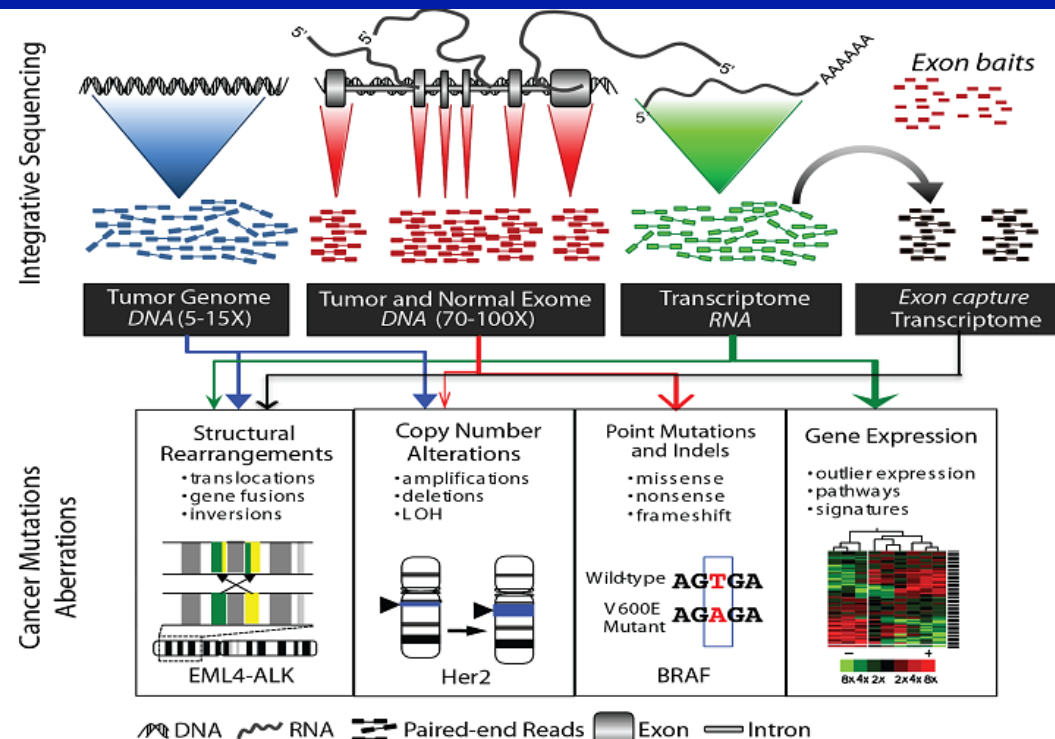

Integrative Sequencing Strategy. Illustrates integration of whole genome sequencing (blue)(carried out as needed), exome capture sequencing for 1-2% of the genome (red), transcriptome or messenger RNA sequencing (green), and exome-capture transcriptome sequencing (black)

Arul Chinnaiyan, M.D., Ph.D.

Prostate Cancer Localization with 3T erMRI: Correlation with Whole-Mount Histopathological Specimens



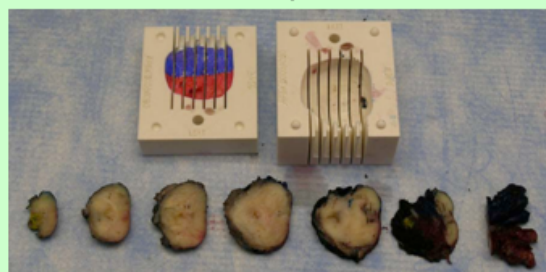

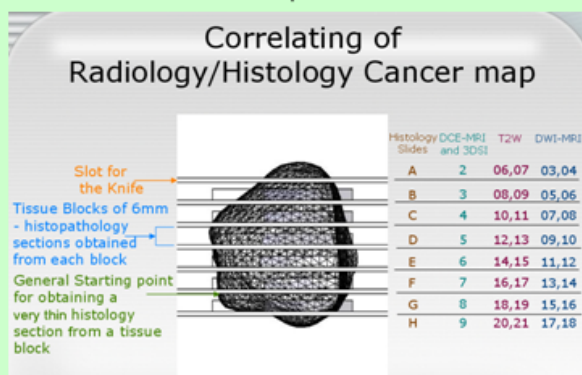

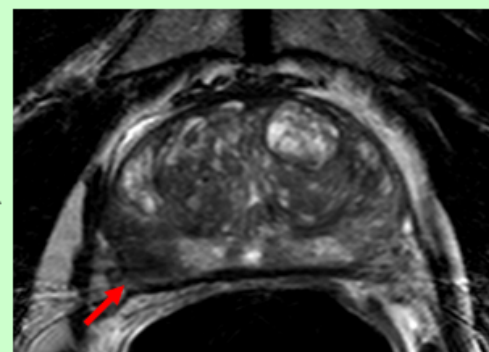

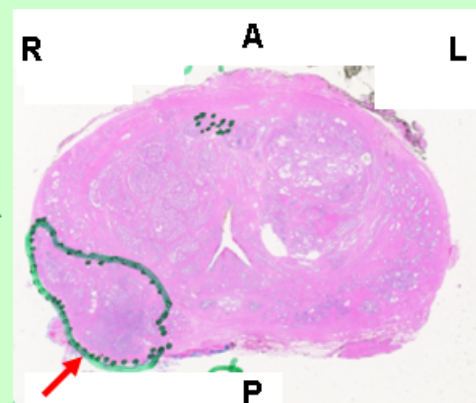

Tumor Detection by MRI

Overall prostate gland

Positive Predictive Value



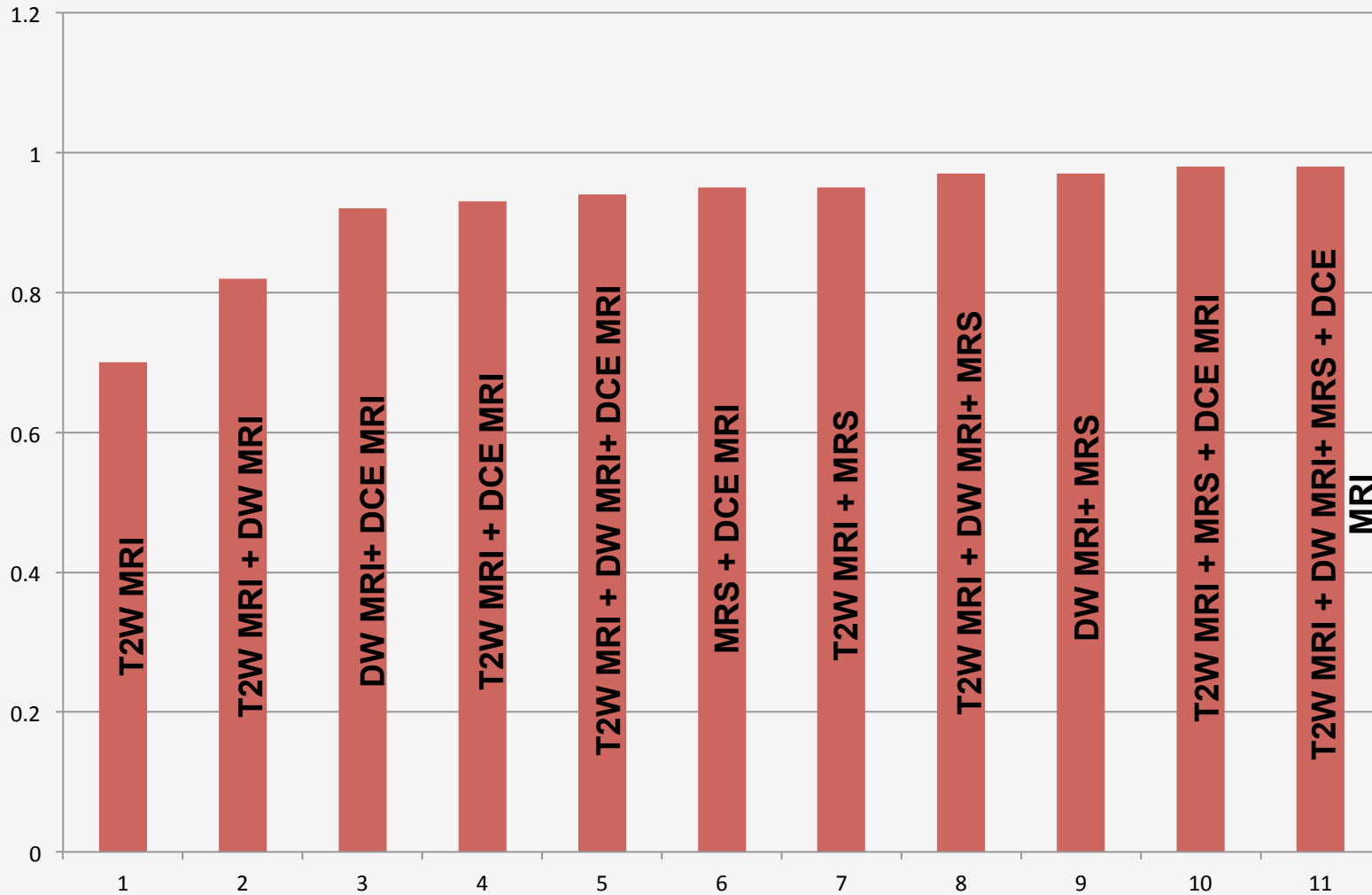

MRI parameters

Negative Predictive Value

Table 2. Positive and negative predictive values for each MRI sequence in different prostate zones

	PZ	CG	A&CG	Overall Gland
% NPV (p value):				
T2W	0.89 (0.02)	0.92 (0.02)	0.93 (0.01)	0.9 (0.01)
ADC	0.87 (0.02)	0.92 (0.02)	0.94 (0.01)	0.89 (0.01)
MRS	0.8 (0.02)	0.91 (0.02)	0.91 (0.01)	0.83 (0.01)
DCE	0.84 (0.02)	0.92 (0.02)	0.92 (0.01)	0.87 (0.01)

PPVs were significantly different among the 4 MRI sequences ($p < 0.01$) whereas NPVs were similar.

To Improve current methods of detection / treatment of PCa:

- Diagnostic imaging
 - Improve MR Imaging sequences
- Devices
 - If we have imaging that can see the tumor in the prostate, can we “hit” it (biopsy device)

Image fusion guided prostate bx

- Work here at NIH leads the way in developing this technology with the help of interdisciplinary collaborative efforts
 - Interventional Radiology, Diagnostic Radiology, Pathology, Engineering, Medical Oncology, CIT, Industry (CRADA Philips)



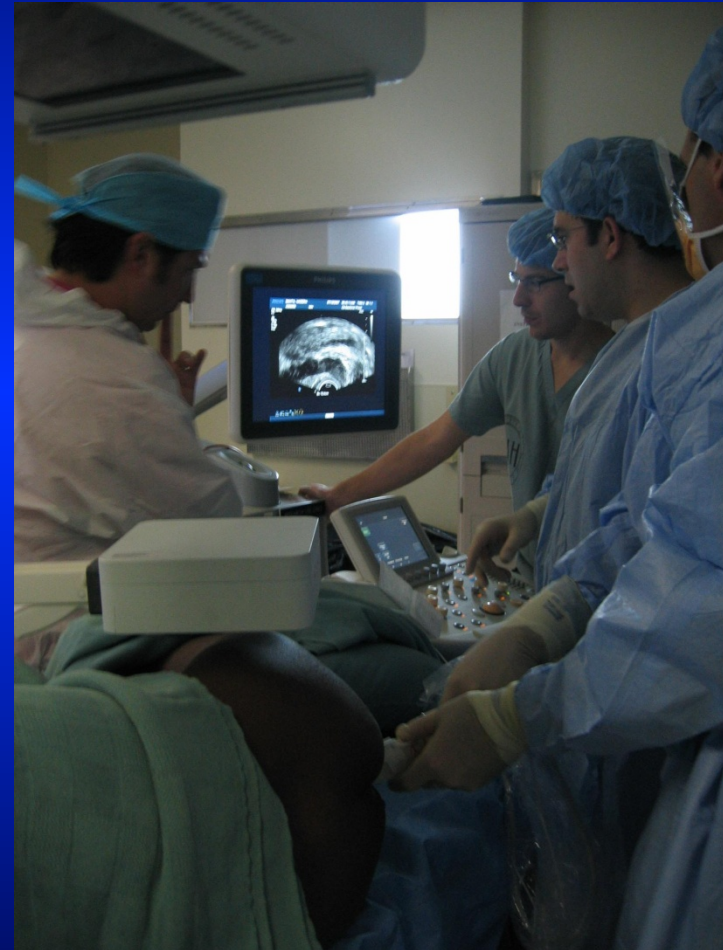

CRADA NIH-Philips medical

Image Fusion Guided Platform (2007)



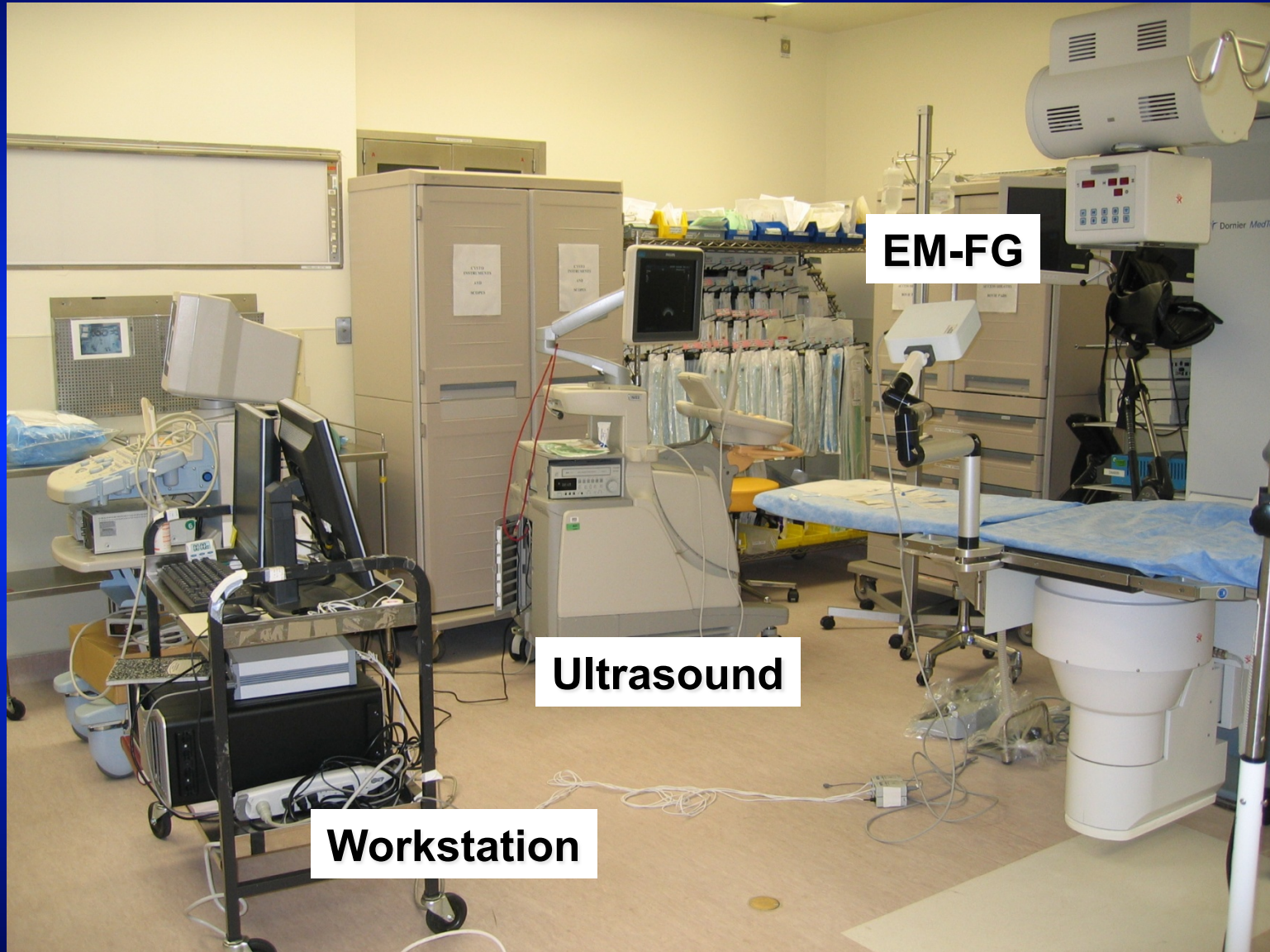

CRADA NIH-Philips medical

Current Platform



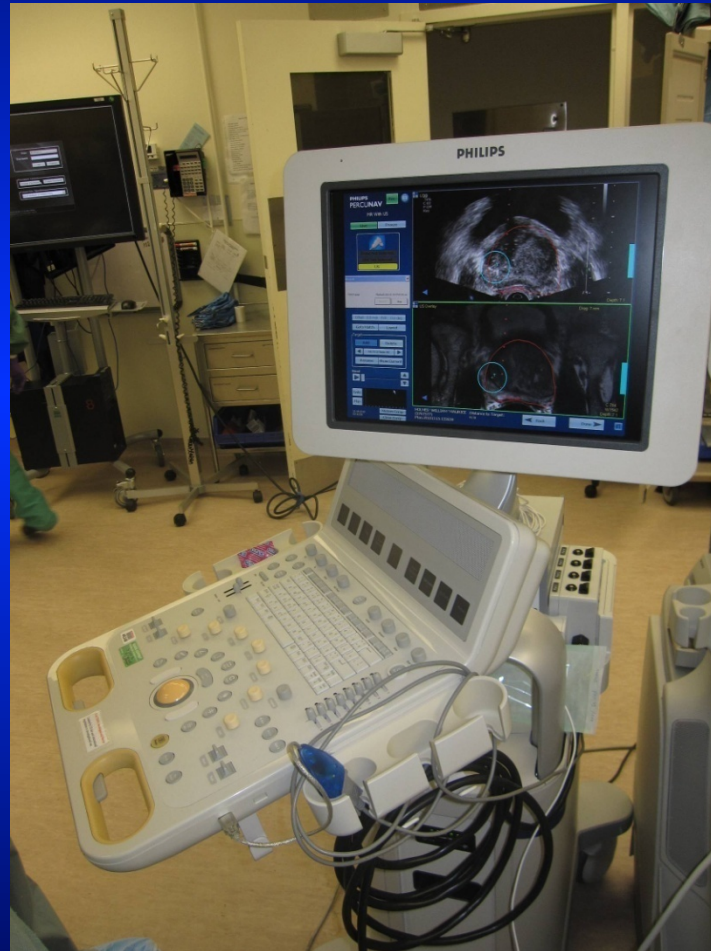

CRADA NIH-Philips medical

Electromagnetic Spatial Tracking System



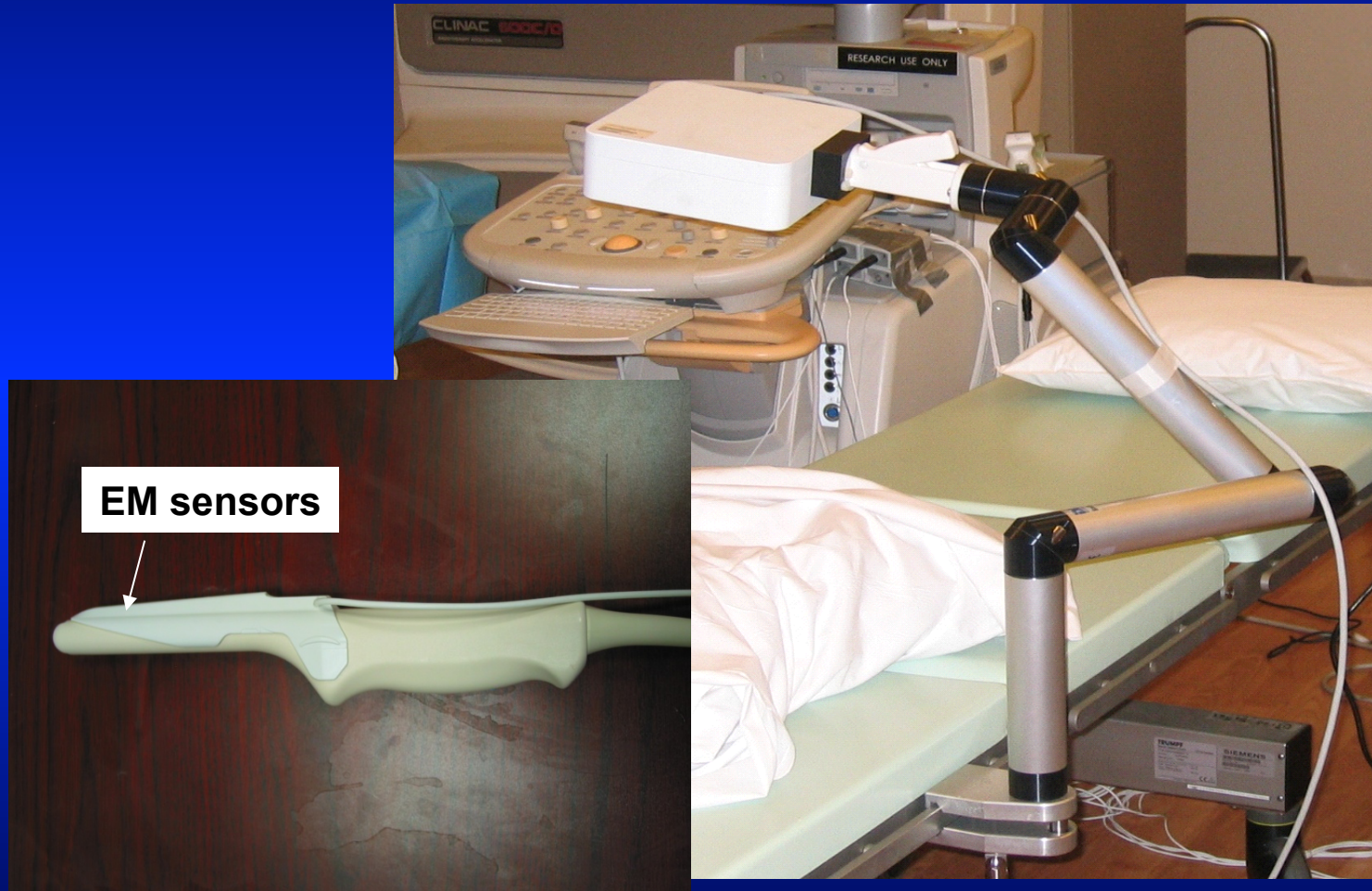

MR-US prostate image fusion





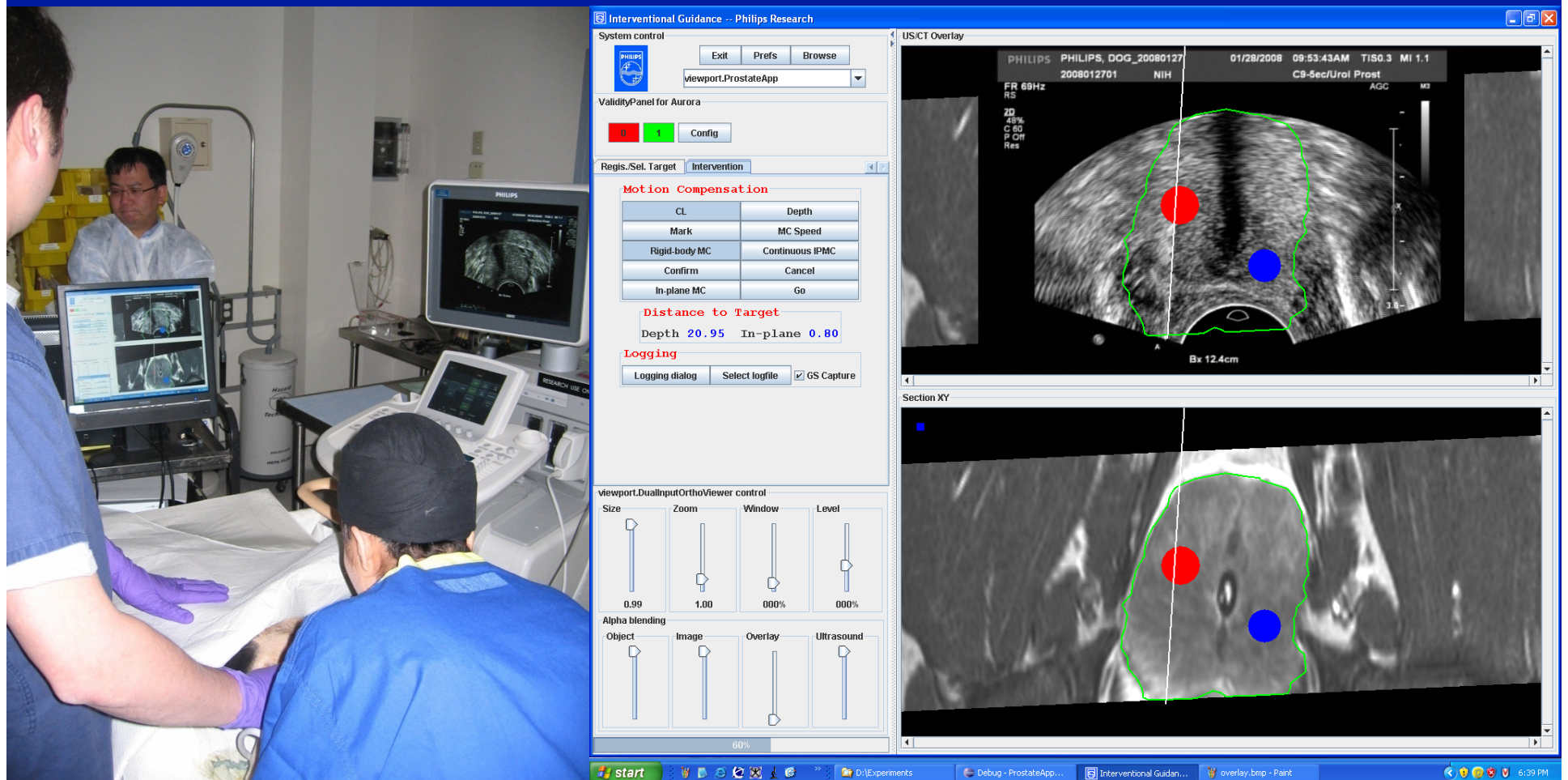

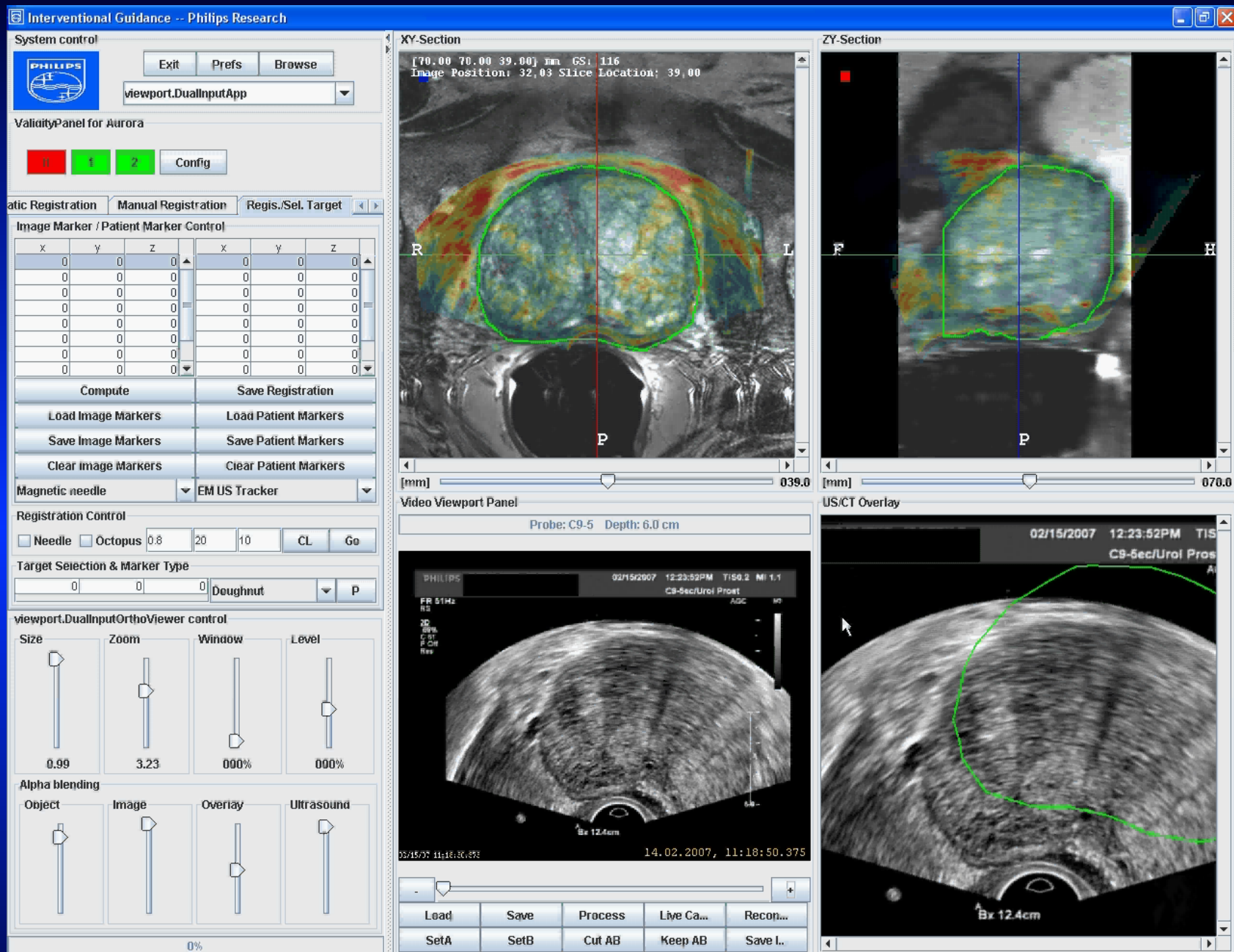

Without motion compensation

Biopsy Procedure

Plan.20130502.085509

Live

Freeze



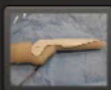

U/S Probe In Range

Offset: 0.0 mm Roll: 0.0 deg

Goto Match

Layout

Target

Add

Associate

Delete

◀ Imported: T3: 09:44:46 ▶

Rename

Show Current

Blend



05-02-2013
16:26:15

Motion Comp

Clear Comp

Distance to Target:
n/a

◀ Back

Done ▶



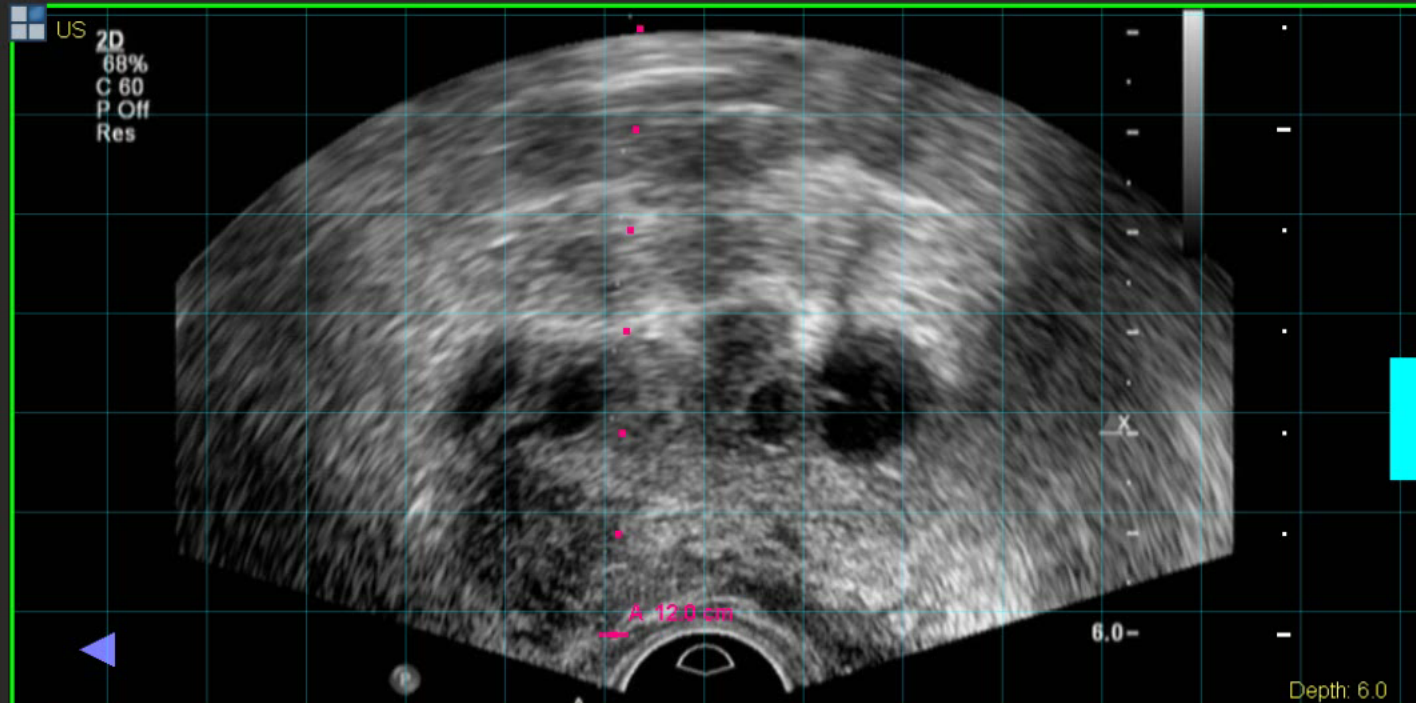

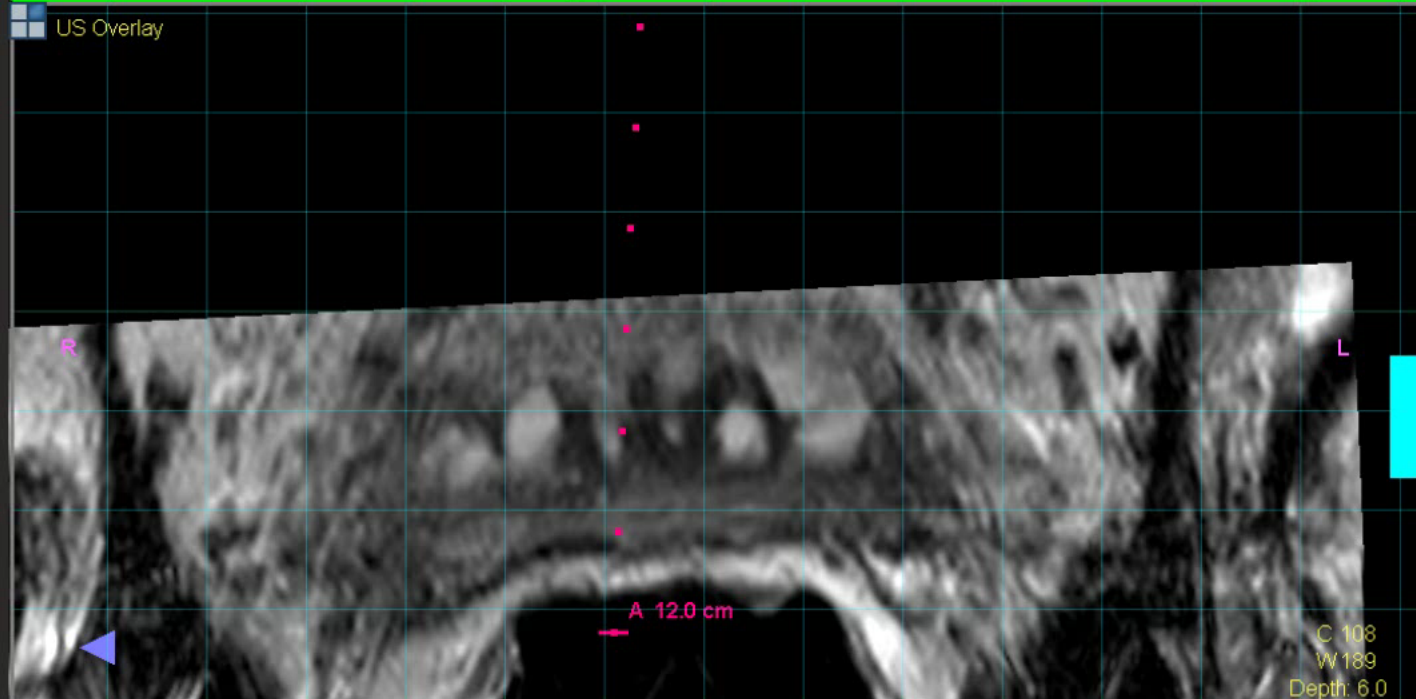

US/CT Overlay

PHILIPS

08/04/2008 07:40:07AM TIS0.2 MI 1.1

C9-Sec/Urol Prost

FR 33Hz
RS

AGC

M3

2D
65%
C 60
P Off
Res



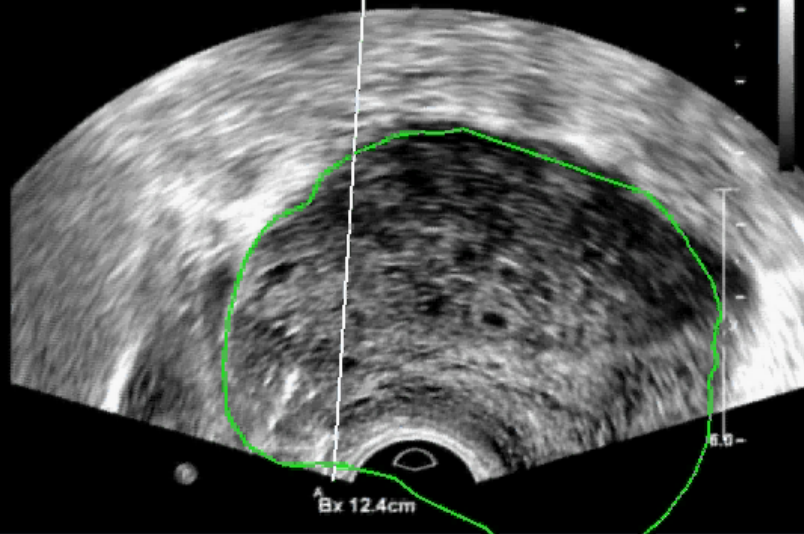

in XY



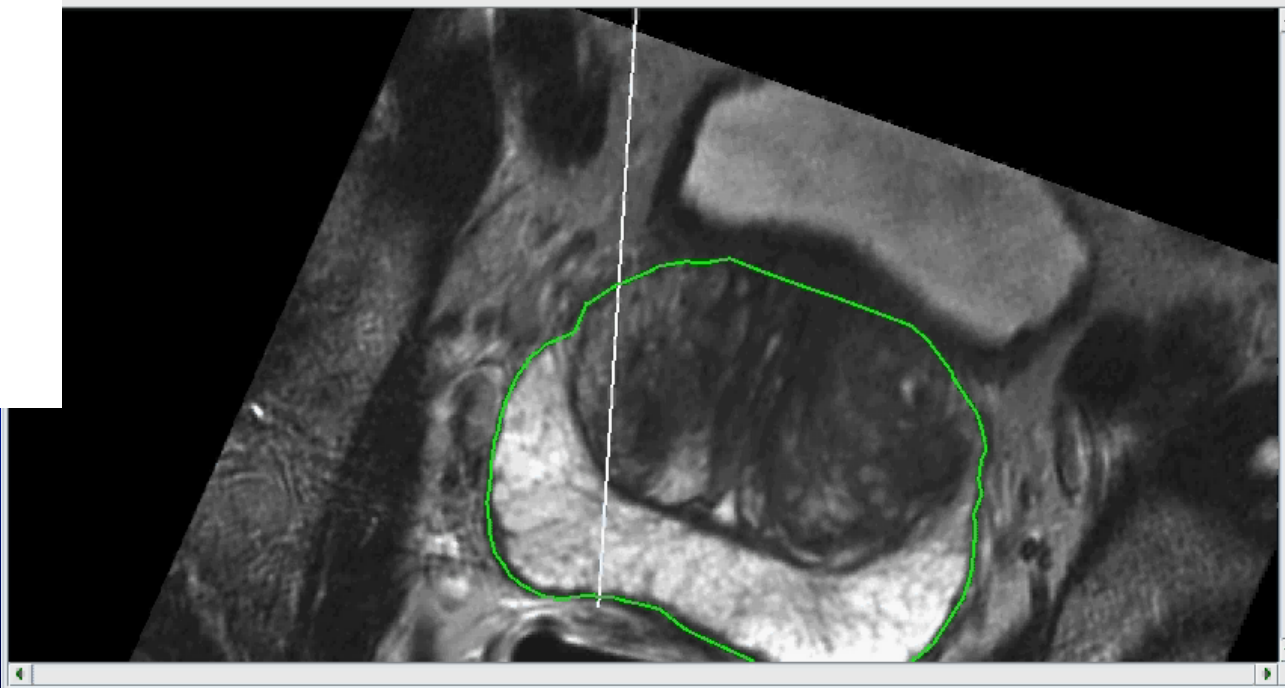

59 yo, PSA=6 ng/mL, with prior negative TRUS biopsy



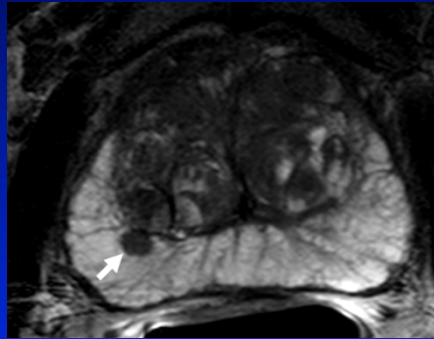

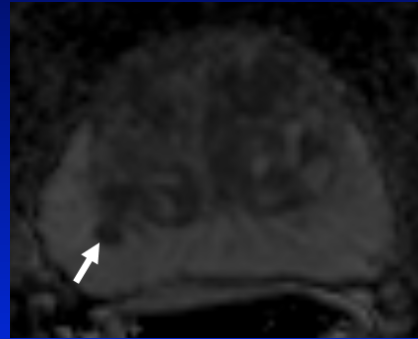

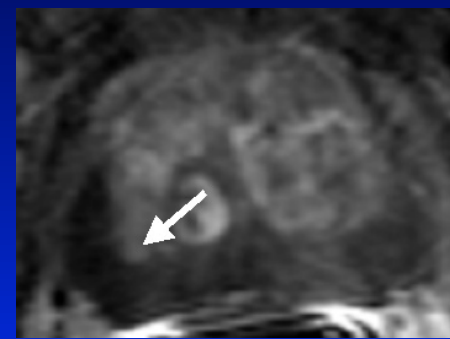

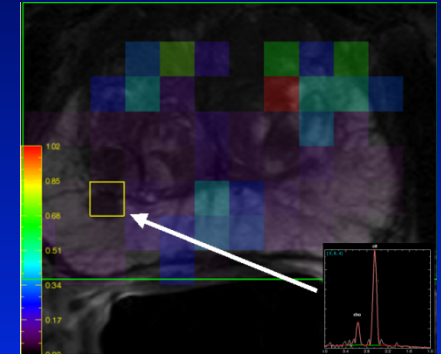

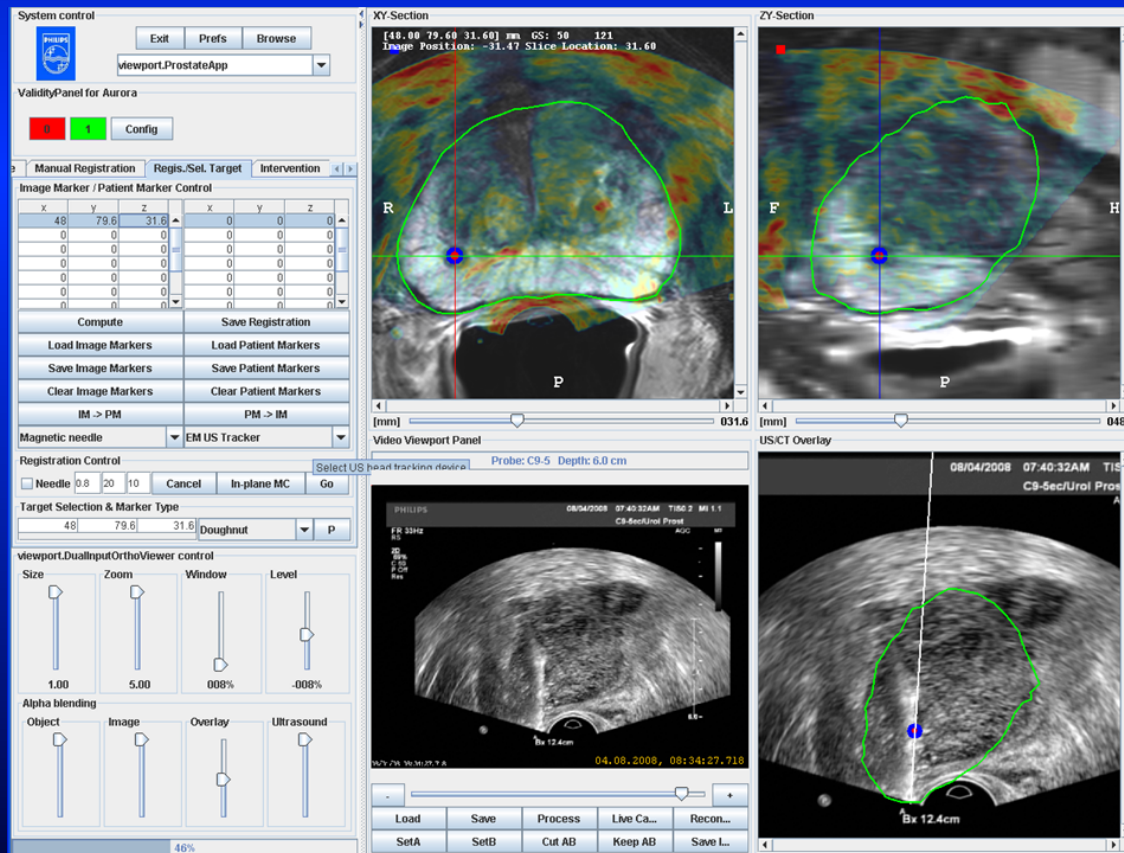

**Gleason 3+4
(70%)**

Oncology: Prostate/Testis/Penis/Urethra

Magnetic Resonance Imaging/Ultrasound Fusion Guided Prostate Biopsy Improves Cancer Detection Following Transrectal Ultrasound Biopsy and Correlates With Multiparametric Magnetic Resonance Imaging

Peter A. Pinto,^{*,†,‡} Paul H. Chung,^{†,§} Ardeshir R. Rastinehad,[§]
Angelo A. Baccala, Jr.,[§] Jochen Kruecker,^{||} Compton J. Benjamin,[§] Sheng Xu,^{||}
Pingkun Yan,^{||} Samuel Kadoury,^{||} Celene Chua,[§] Julia K. Locklin,[§] Baris Turkbey,[§]
Joanna H. Shih,[§] Stacey P. Gates,[§] Carey Buckner,[§] Gennady Bratslavsky,[§]
W. Marston Linehan,[§] Neil D. Glossop,^{||} Peter L. Choyke,[¶] and Bradford J. Wood[‡]

From the Urologic Oncology Branch (PAP, PHC, ARR, AAB, CJB, CC, GB, WML) and Molecular Imaging Program (BT, PLC), Center for Cancer Research, and Center for Interventional Oncology, Department of Radiology and Imaging Sciences (JKL, SPG, CB, BJW), Clinical Center & National Cancer Institute, National Institutes of Health, Bethesda, and Biometric Research Branch, Division of Cancer Treatment and Diagnosis, National Cancer Institute, National Institutes of Health, Rockville, Maryland, Philips Healthcare, Toronto, Canada (NDG), and Philips Research North America, Briarcliff Manor, New York (JK, SX, PY, SK, JHS)

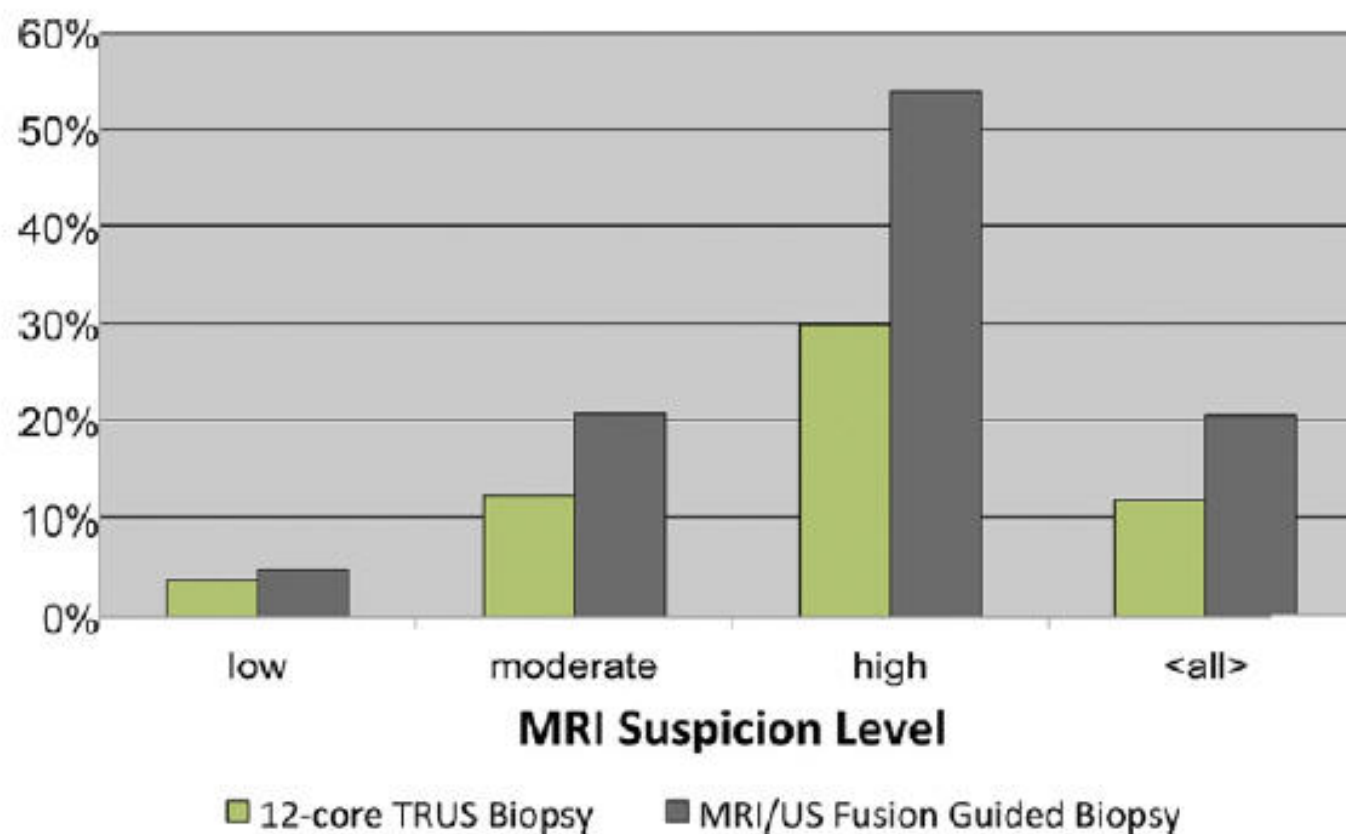

Figure 2. Cancer detection rates for biopsy cores were compared between standard 12-core TRUS biopsy alone and MRI/US fusion guided biopsy alone.

Documenting the location of prostate biopsies with image fusion

Baris Turkbey*, Sheng Xu[†], Jochen Kruecker[†], Julia Locklin[‡], Yuxi Pang[§],
Marcelino Bernardo^{*†}, Maria J. Merino^{††}, Bradford J. Wood[‡], Peter L. Choyke*
and Peter A. Pinto^{††}

**Molecular Imaging Program, ^{††}Laboratory of Pathology, and ^{††}Urologic Oncology Branch, NCI, NIH, [‡]Center for Interventional Oncology, NCI and Radiology and Imaging Sciences, Clinical Center, NIH, Bethesda, MD, [†]Philips Research North America, Briarcliff Manor, NY, [§]Philips Healthcare, Cleveland, OH, and [†]SAIC-Frederick, NCI-Frederick, Frederick, MD, USA*

BJU Int. 2011 Jan;107(1):53-7.



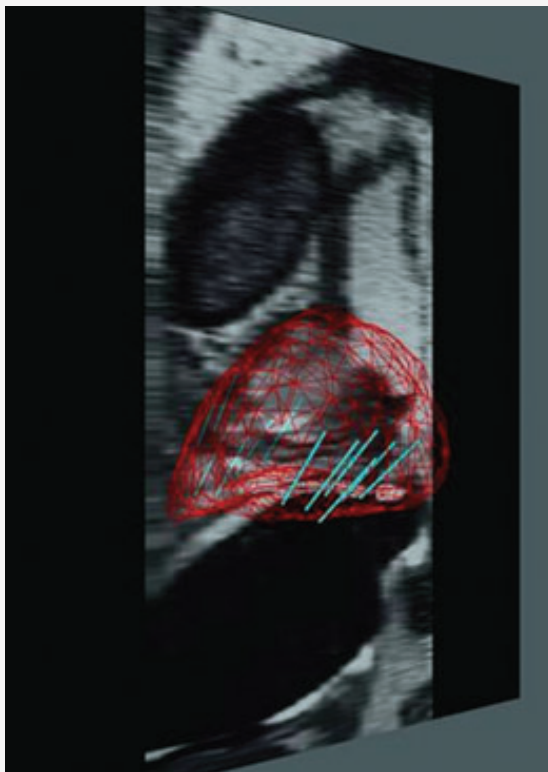

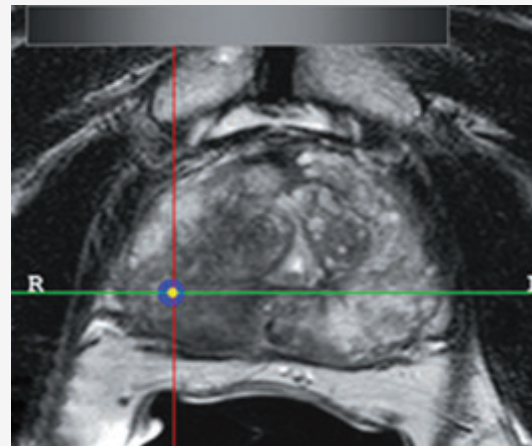

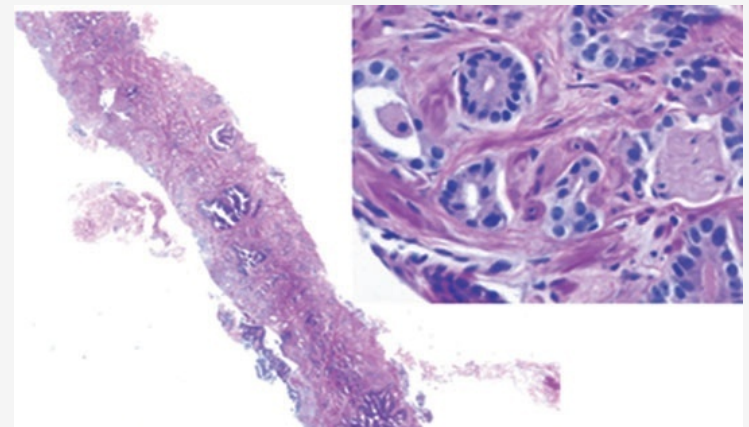

Multiparametric Magnetic Resonance Imaging and Ultrasound Fusion Biopsy Detect Prostate Cancer in Patients with Prior Negative Transrectal Ultrasound Biopsies

Srinivas Vourganti,^{*,†} Ardeshir Rastinehad,^{†,‡} Nitin K. Yerram,^{*} Jeffrey Nix,^{*} Dmitry Volkin,^{*} An Hoang,^{*} Baris Turkbey,^{*} Gopal N. Gupta,^{*} Jochen Kruecker,[‡] W. Marston Linehan,^{*} Peter L. Choyke,^{*} Bradford J. Wood[§] and Peter A. Pinto^{*,||}

From the Urologic Oncology Branch (SV, AR, NKY, JN, DV, AH, GNG, WML, PAP) and Molecular Imaging Program (BT, PLC), National Cancer Institute, and Center for Interventional Oncology, Department of Radiology and Imaging Sciences (BJW, PAP), National Institutes of Health, Bethesda, Maryland, and Philips Research North America, Briarcliff Manor, New York (JK)

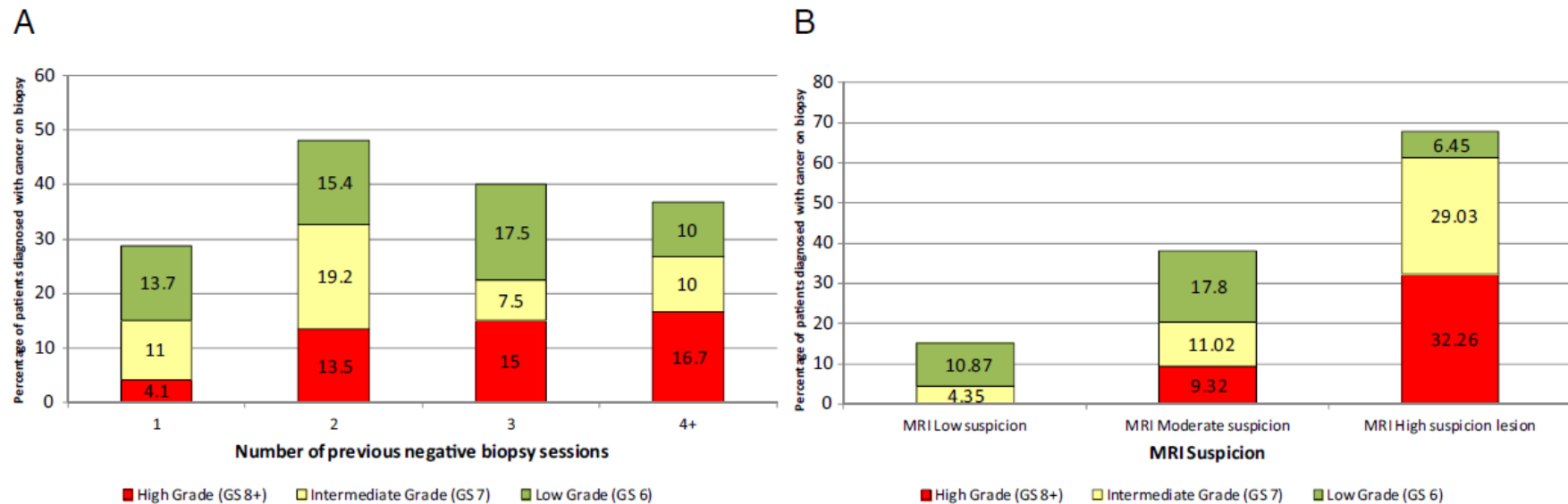

Figure 1. Diagnostic yield stratified by number of previous negative biopsies (A) and by MRI suspicion level (B). Diagnostic yield is further broken down into Gleason grade (low grade GS 6, intermediate grade GS 7 and high grade GS 8–10).

Table 2. Biopsy results stratified by standard TRUS vs targeted MRI/US fusion platform

	All cancers	Low Grade (GS 6)	Intermediate Grade (GS 7)	High Grade (GS 8+)
Either modality detected	73	28	24	21
MRI targeting detected	56 (76.7%)	16 (57.1%)	19 (79.2%)	21 (100%)
US guided detected	45 (61.6%)	23 (82.1%)	12 (50%)	10 (47.6%)
Both modalities detected	28	11	7	10
MRI targeting upgraded risk	28 (38.4%)	5 (17.9%)	12 (50%)	11 (52.3%)

Other Applications for Physicians

- Active Surveillance

Active Surveillance

- Established treatment option for low grade low volume prostate cancer
- Can MRI help ?
 - Detect higher grade or volume tumors
 - Allow ***patients*** to feel more comfortable with AS
 - Allow ***physicians*** to feel more comfortable with AS

NCI Protocol:

Prostate MRI / Bx and Active Surveillance

Pt. Demographics	
N	74
Mean Age	60.5
Race	
White	63
African American	11
Clinical Stage	
T1c	74
Mean PSA	4.79
Mean PSA Density	0.09
Mean MRI Volume	52



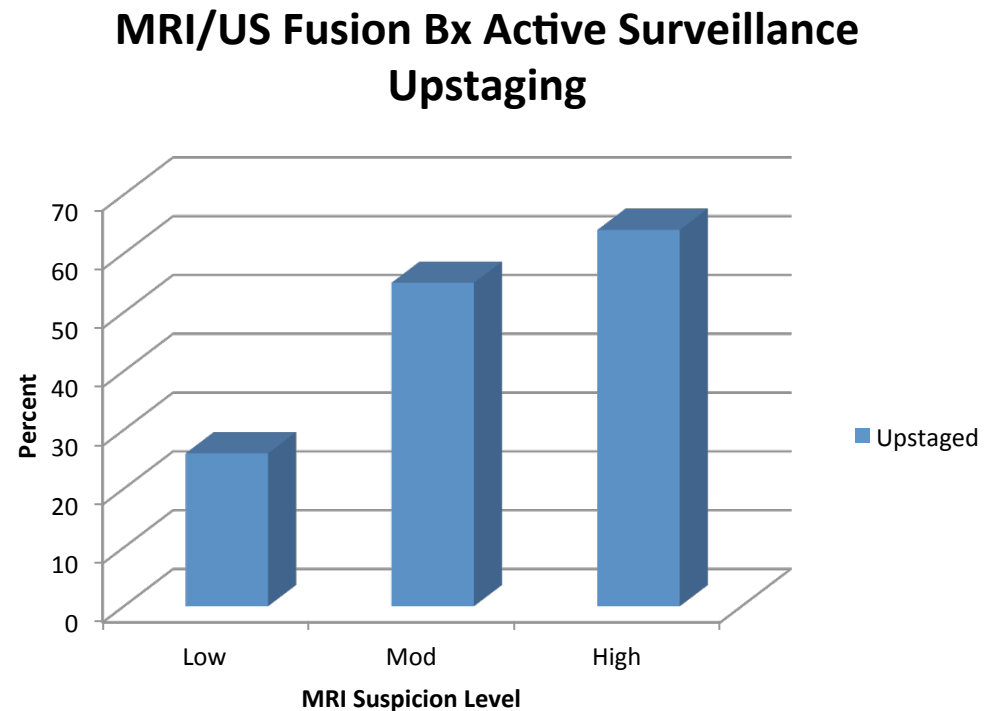

- **AS criteria: Gleason ≤ 6 ; PSAD ≤ 0.15 ; cT 1; ≤ 2 cores +; $\leq 50\%$ any core**
- **MRI/US fusion bx was median 8 mos from initial outside biopsy**
- **41% of patients re-staged & no longer AS candidates based on grade/volume**
- **Risk of staging out of AS increases based on MRI suspicion level**

Other applications for Physicians

- **Treatment**

60 year old healthy male

- Elevated PSA led to a standard of care random 12 core prostate biopsy
- Only 5% Gleason 6 in a single core
- Low grade low volume cancer does not need to be treated, let alone even discovered

Enrolled in NCI protocol



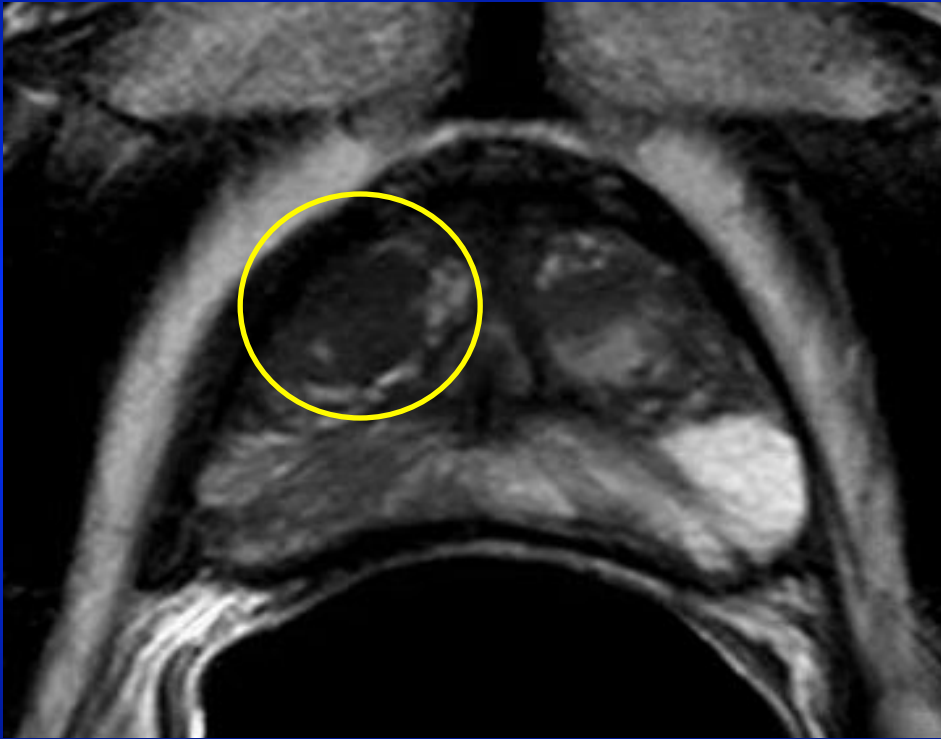

- Image directed biopsy
Gleason 8 in 100% of the cores
- Final pathology after surgical removal had Gleason 8 cancer in over 50% of the prostate
- Harms vs Benefit ?

63 years old, 4 prior negative TRUS biopsies, PSA 12.8

- 2 MRI lesions (apical anterior central)
- 12 core extended sextant TRUS biopsy cores all negative
- All MRI/TRUS targeted biopsies positive
- Gleason 4+4=8 (85% of cores)



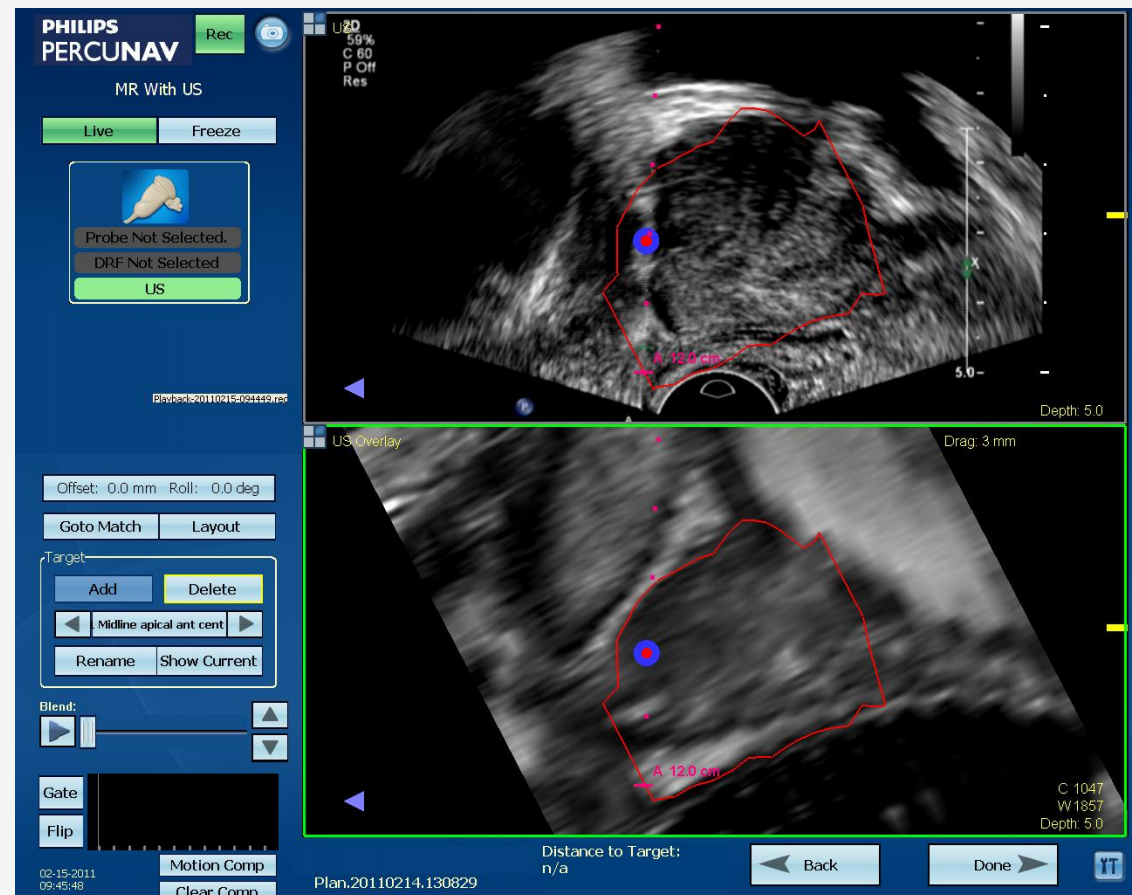

68 year old with elevated PSA

- Extended sextant 12 core TRUS biopsy is negative for cancer
- PSA continues to rise
- Each year for the next 5 years TRUS biopsies are negative
- 7th year a saturation prostate biopsy under anesthesia is negative

Multiparametric Prostate MRI



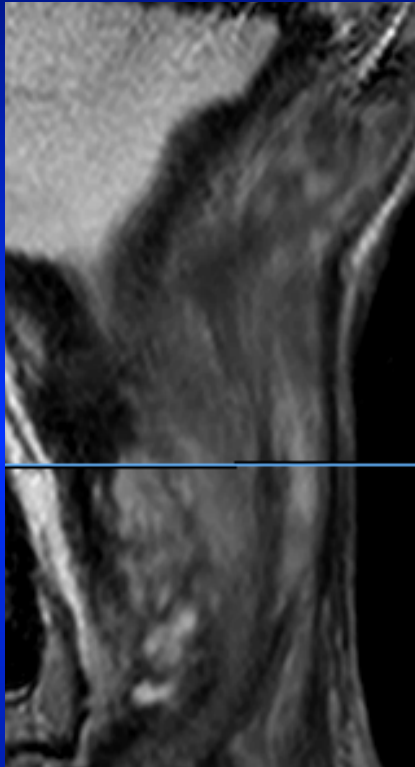

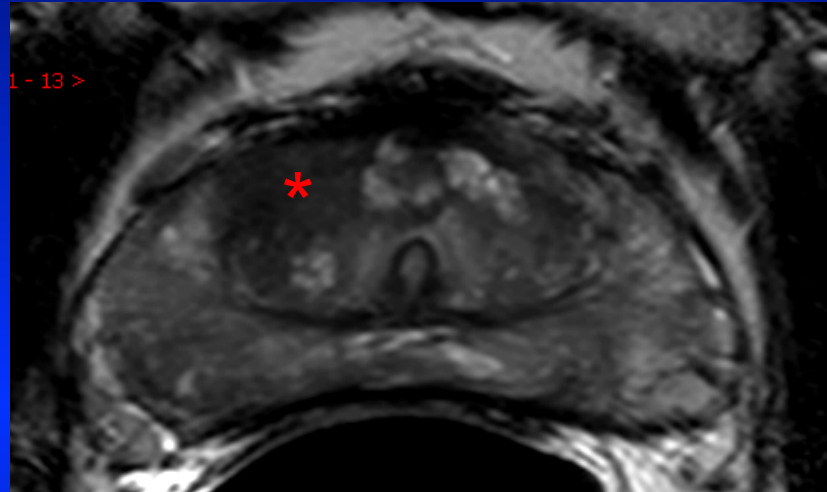

Right mid anterior
central gland lesion

T2 +

DWI +

DCE +

MRS +



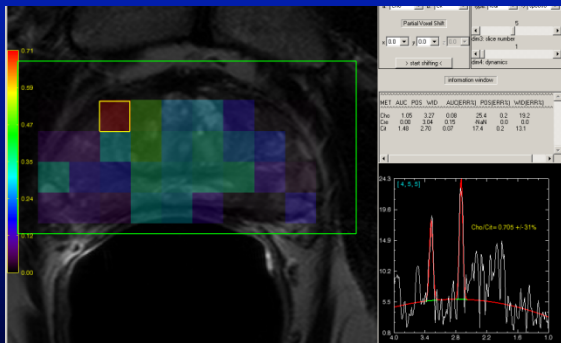

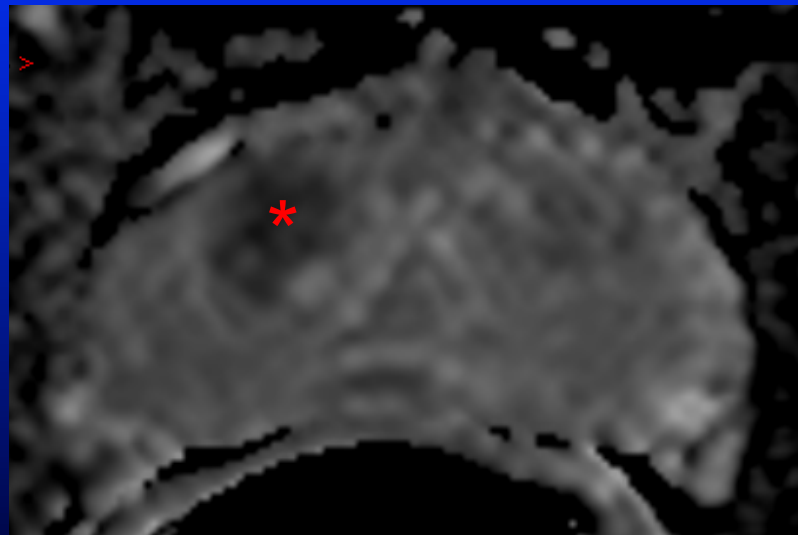

MRI / TRUS Guided Biopsy

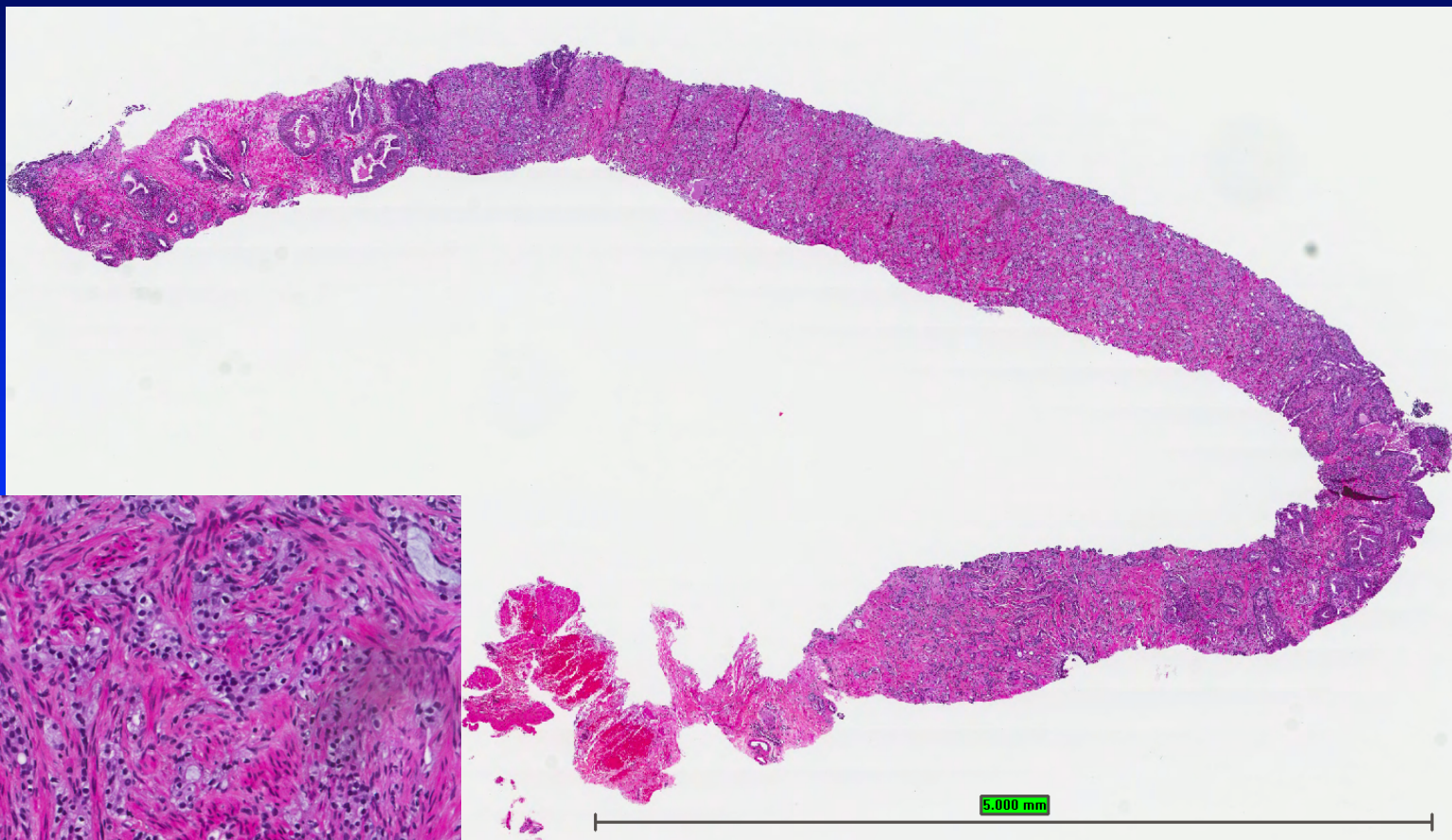

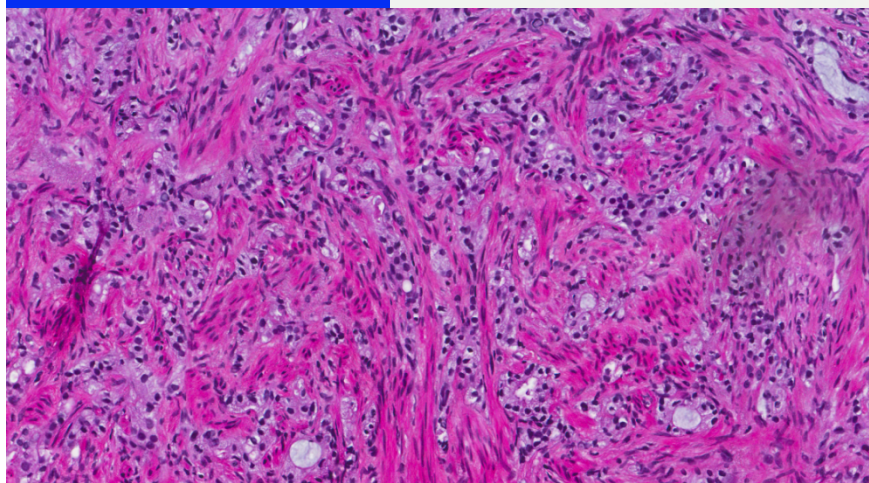

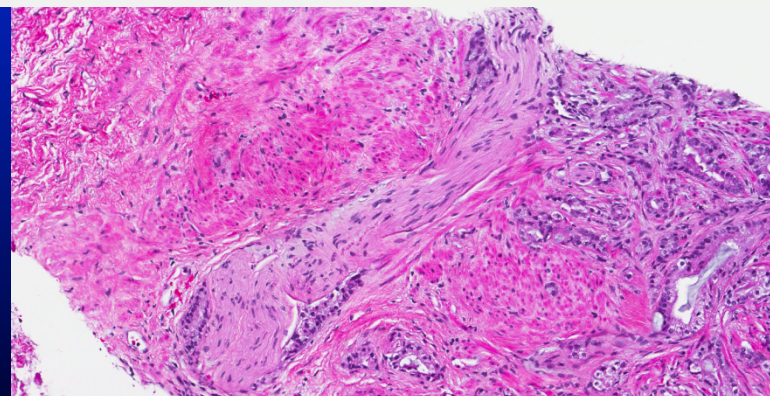

Gleason 4+5=9

57 year old healthy male

- T1c prostate cancer Gleason 3+3=6 in 5% of 1 out of 12 biopsy cores
- Patient considering
 - Active Surveillance
 - Bilateral nerve sparing radical prostatectomy
 - Radioactive seed implantation

Prostate MRI



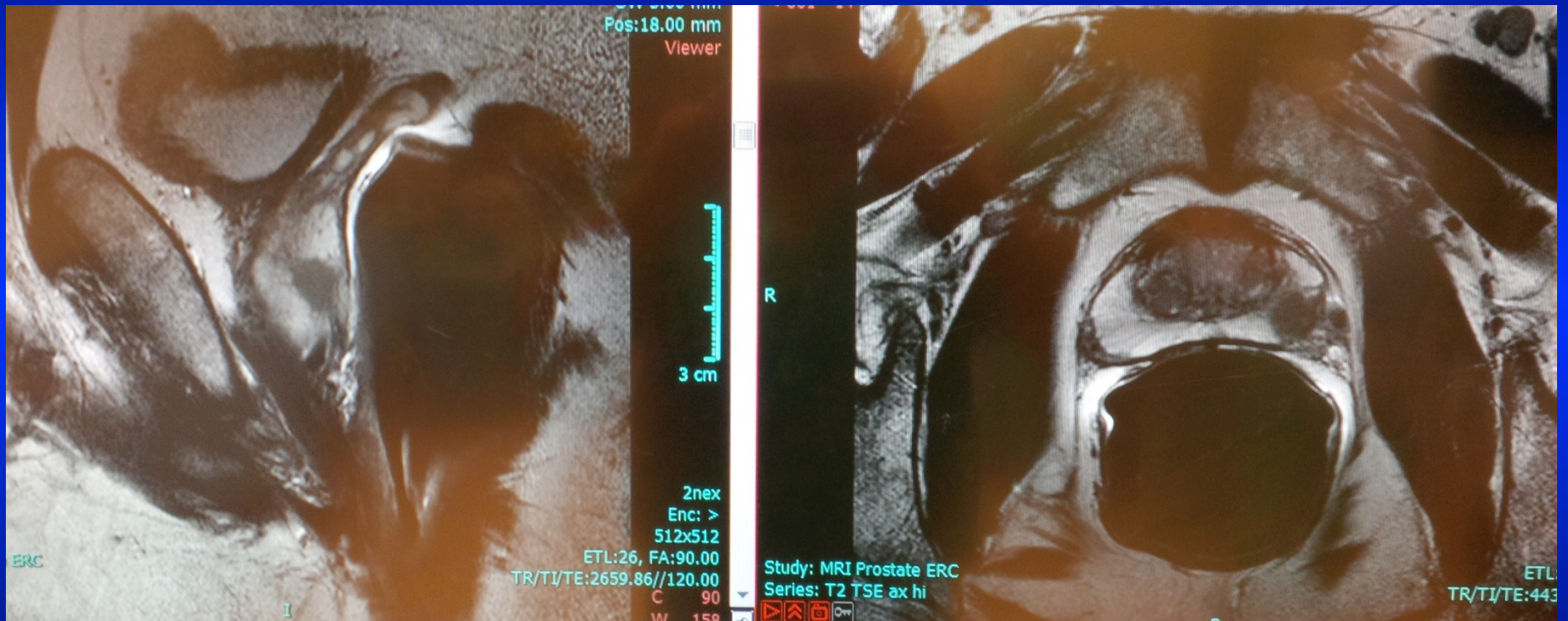

Large left mid lesion suspicious for high grade cancer and extracapsular extension into the left neurovascular bundle

MRI / TRUS Guided Biopsy



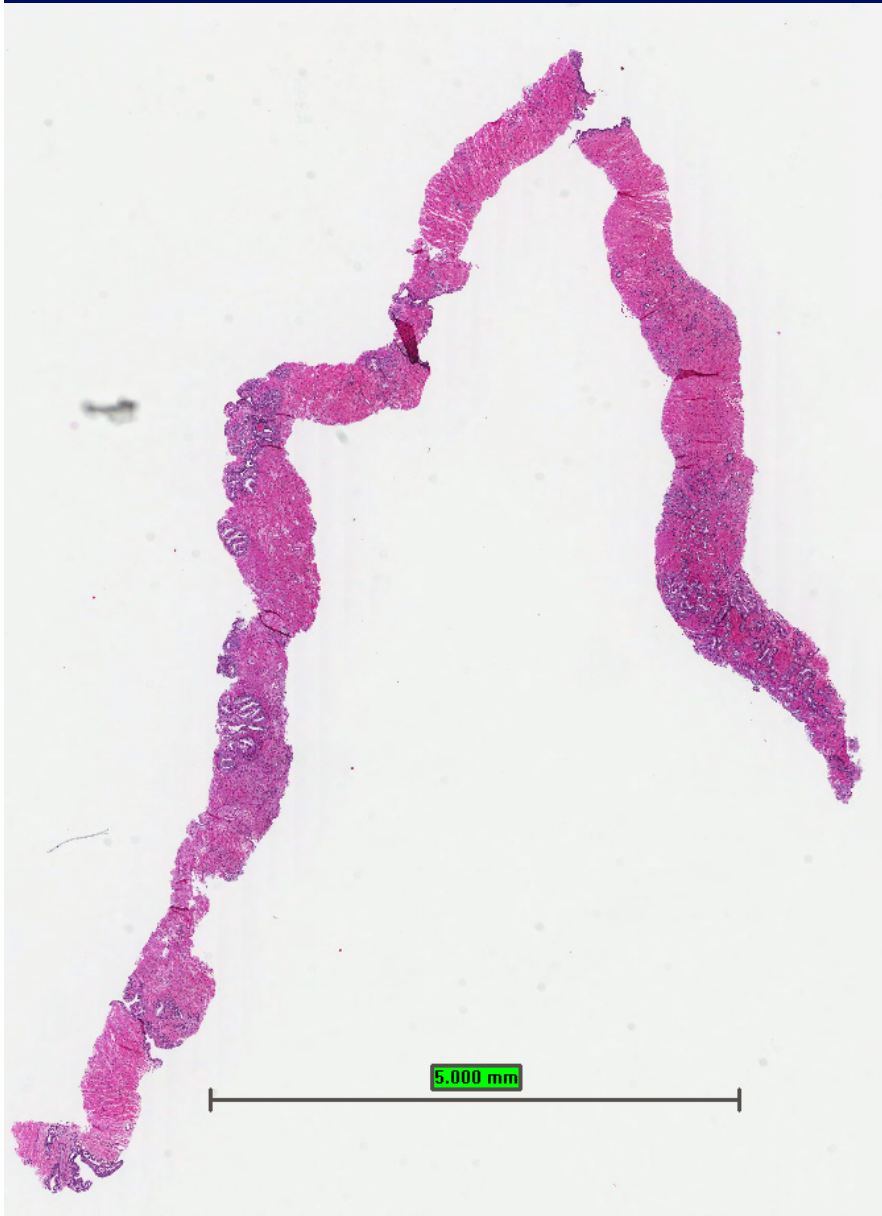

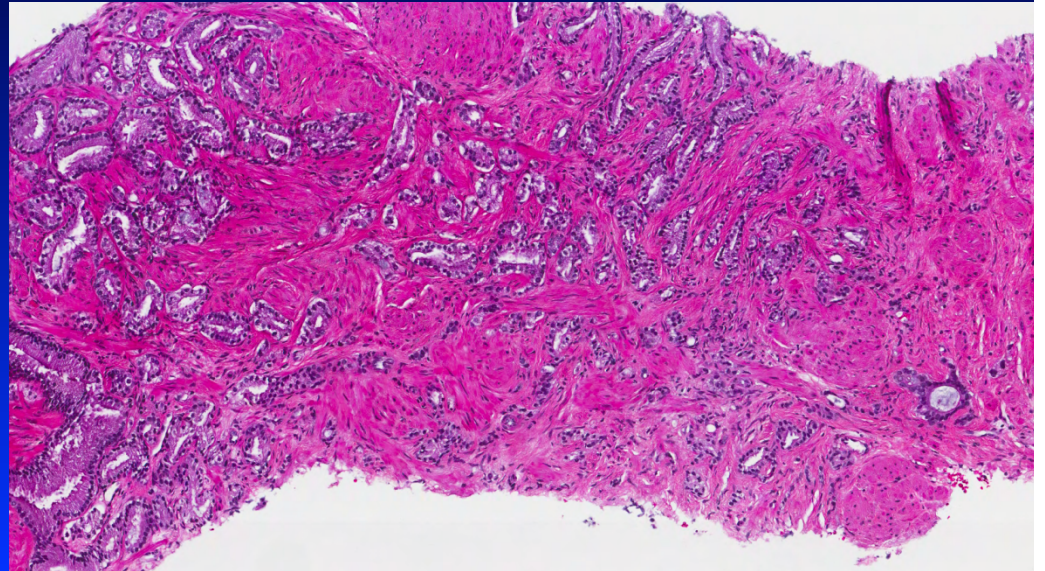

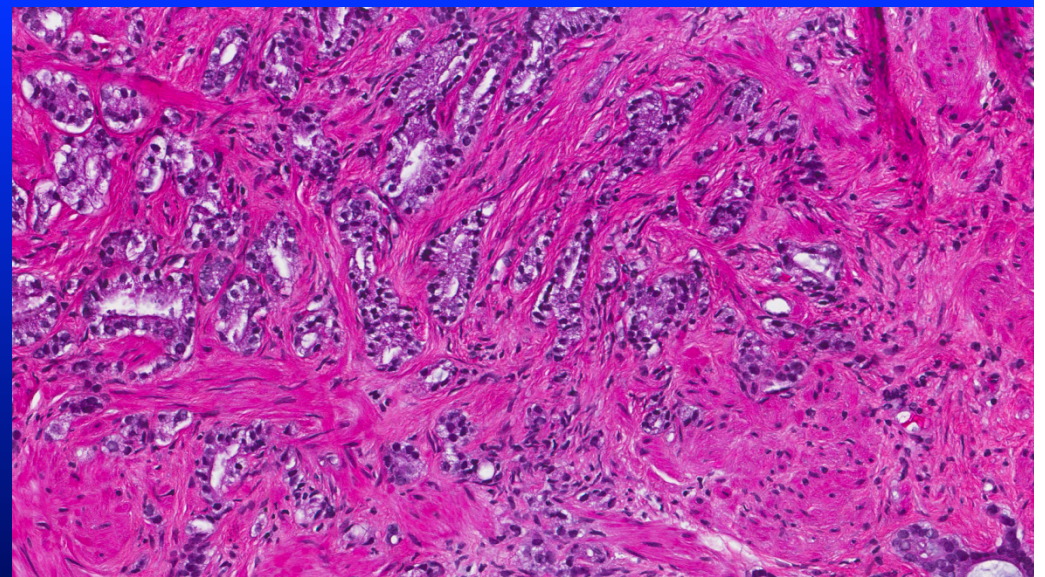

Gleason 4+4=8

57 year old healthy male

- T1c prostate cancer
Gleason 3+3=6 in 5%
of 1 out of 12 biopsy
cores
- Patient considering
 - Active Surveillance
 - Bilateral nerve sparing
radical prostatectomy
 - Radioactive seed
implantation
- T3a prostate cancer
Gleason 4+4=8 in 60%
of the tumor specific
biopsy
- Patient considering
 - Unilateral nerve sparing
radical prostatectomy
with extended LN
dissection
 - XRT with 2 to 3 years of
medical castration
therapy

Summary

- Recent advances in prostate imaging and biopsy devices may for the first time hint toward an opportunity to screen effectively (disregard indolent tumors and detect aggressive ones)
- But there is much work to still be done (clinical trials)

Acknowledgements



Urologic Oncology Branch, NCI

